Anatomy  
Passion

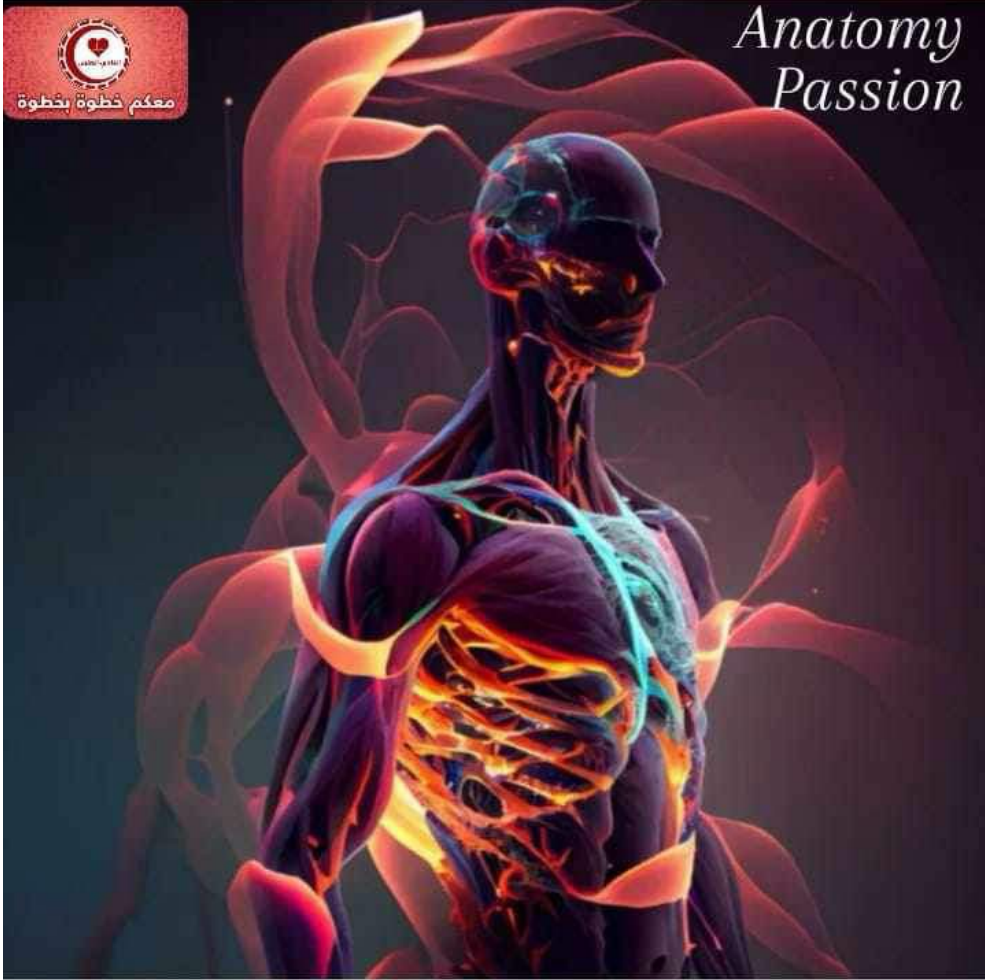

Lecture: Lab 5

Done By: Ramzi abujamous

# Lab 5

## Muscles of Upper Limb



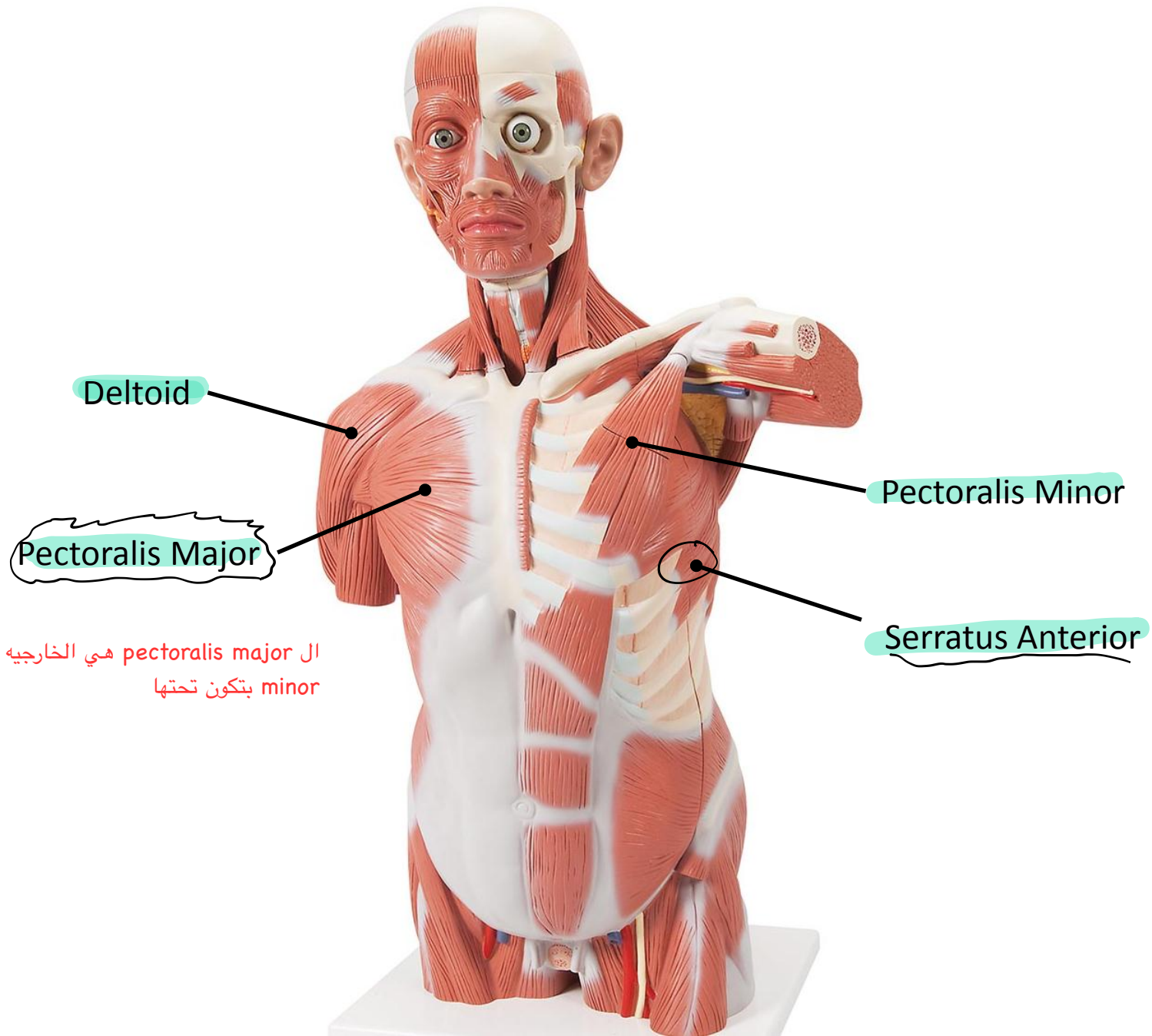

ال pectoralis major هي الخارجيه اما ال minor بتكون تحتها



شكل مربع

رافضة

Levator Scapulae

Rhomboideus Minor

Spin of the scapulae فوق ال

Supraspinatus

Spin of the scapulae تحت ال

Infraspinatus



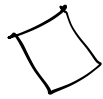

شكل مربع

Rhomboideus Major

التي تحت major

منشوف من قدام ومن وراء

Deltoid

Latissimus Dorsi



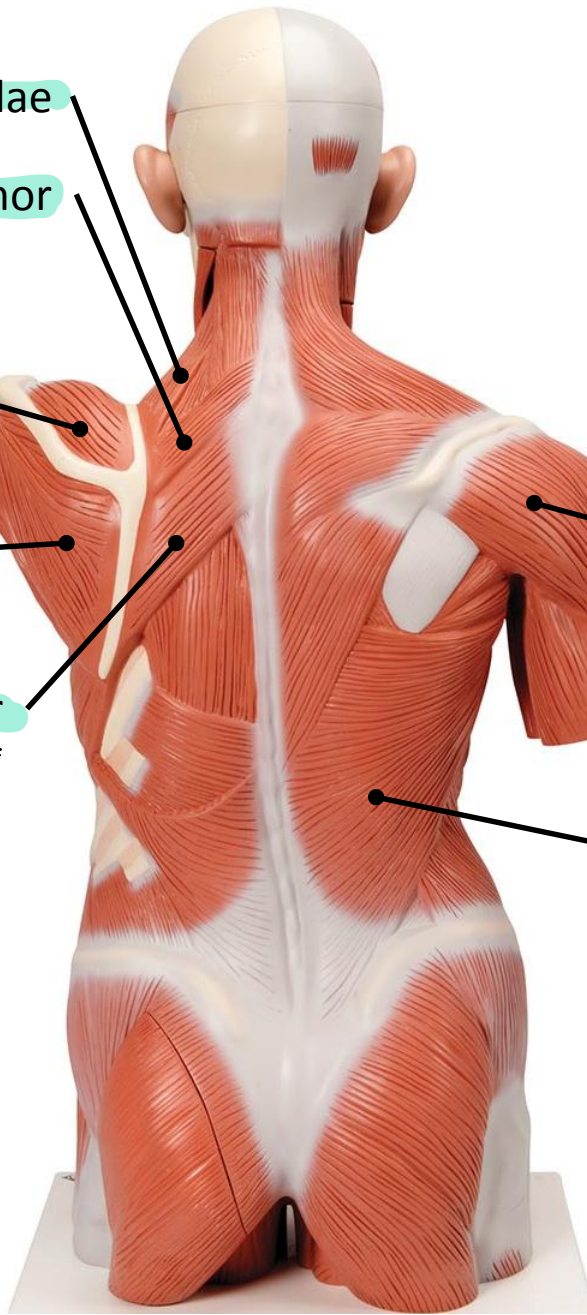

Back view of the scapulae



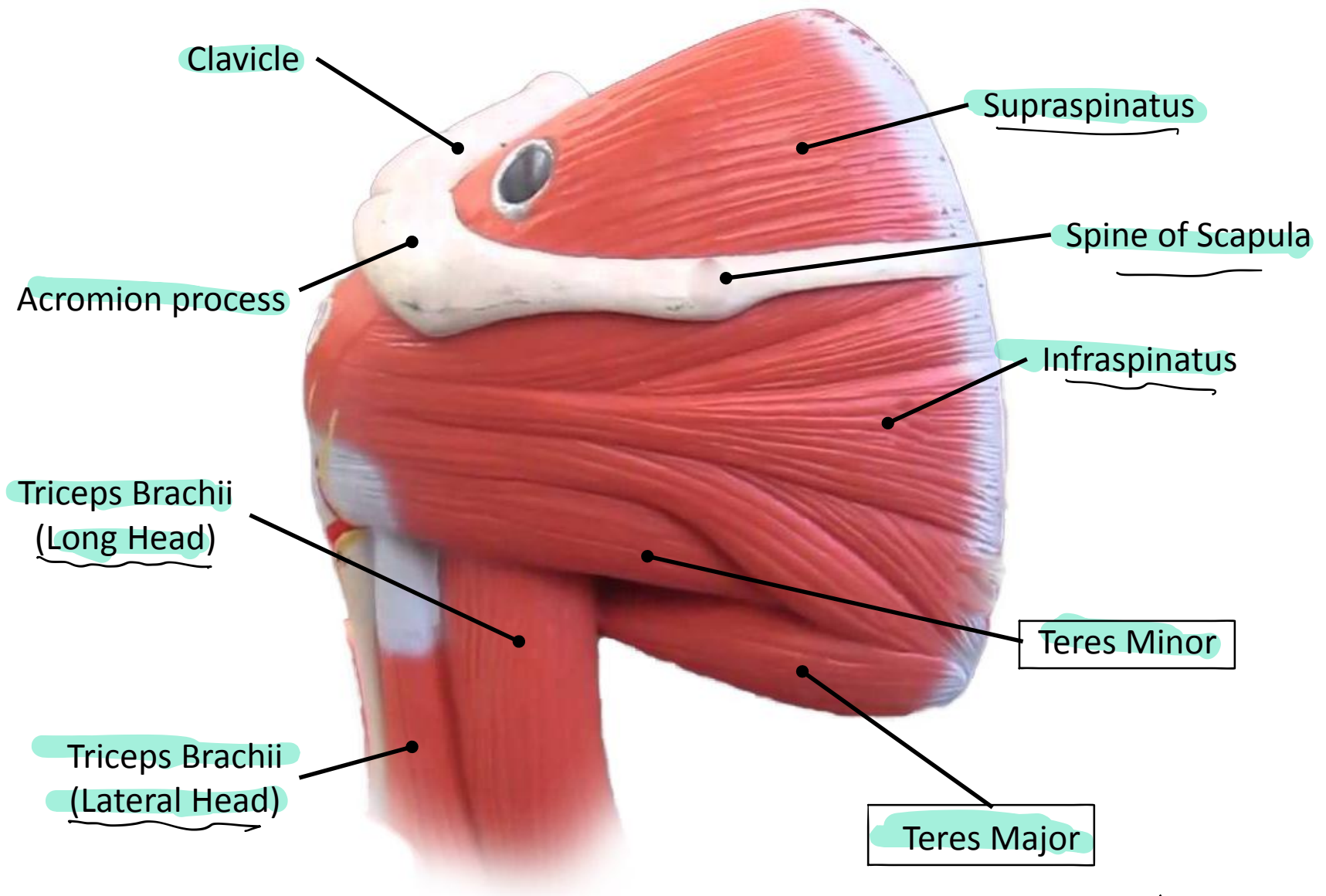

ال major ١٢



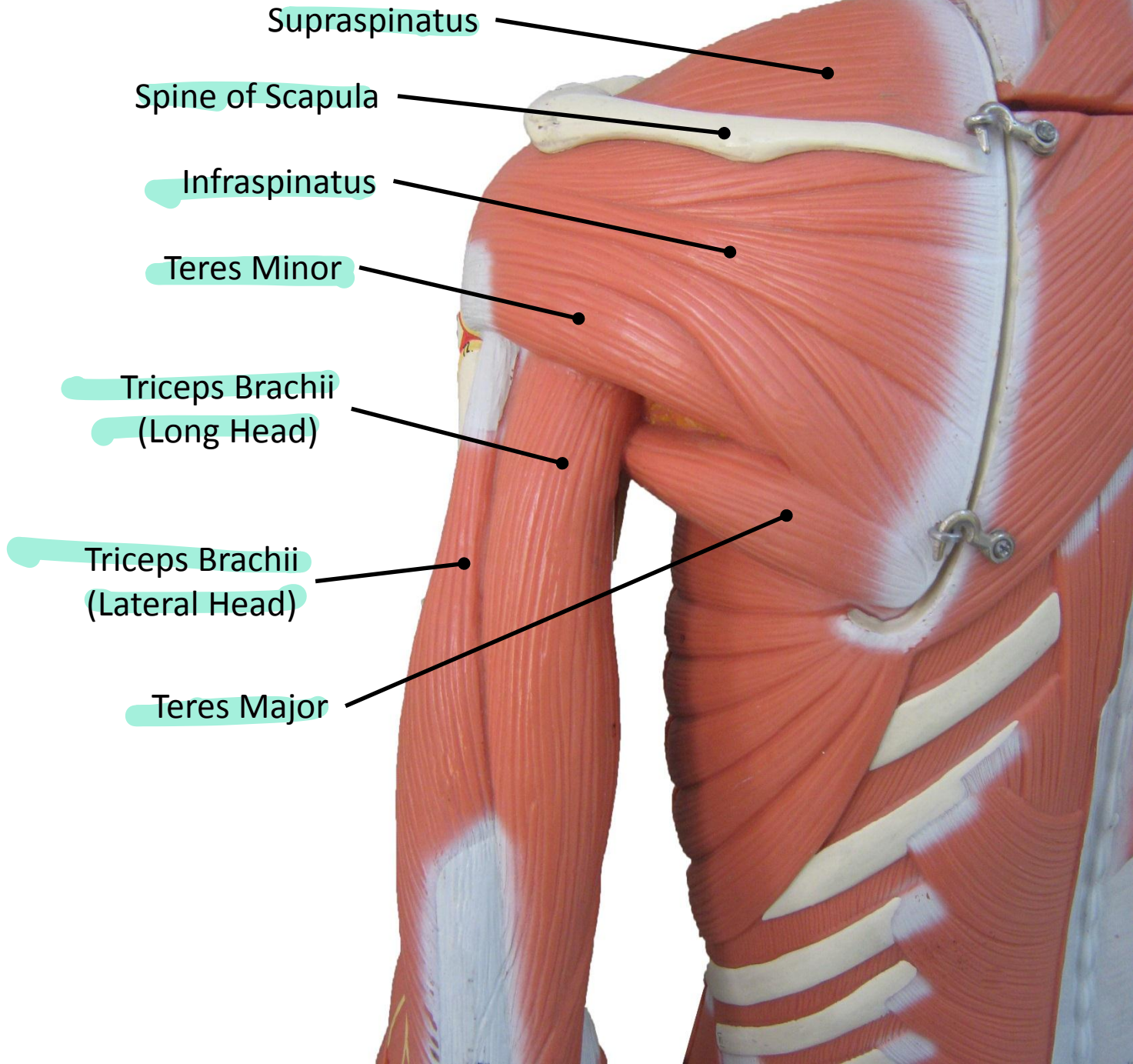

Supraspinatus

Spine of Scapula

Infraspinatus

Teres Minor

Triceps Brachii  
(Long Head)

Triceps Brachii  
(Lateral Head)

Teres Major

Biceps Brachii  
(Short Head)

في ال (Biceps) ال (Head) الذي يبين  
على الصورة هو ال يكون بالحقيقة  
هو ال (short head)  
والهيكس م كايح

Biceps Brachii  
(Long Head)

Subscapularis

Coracobrachialis

medial to Biceps

Biceps Brachii

Brachialis

(Biceps Brachii) ال كايح

Pronator Teres

Brachioradialis



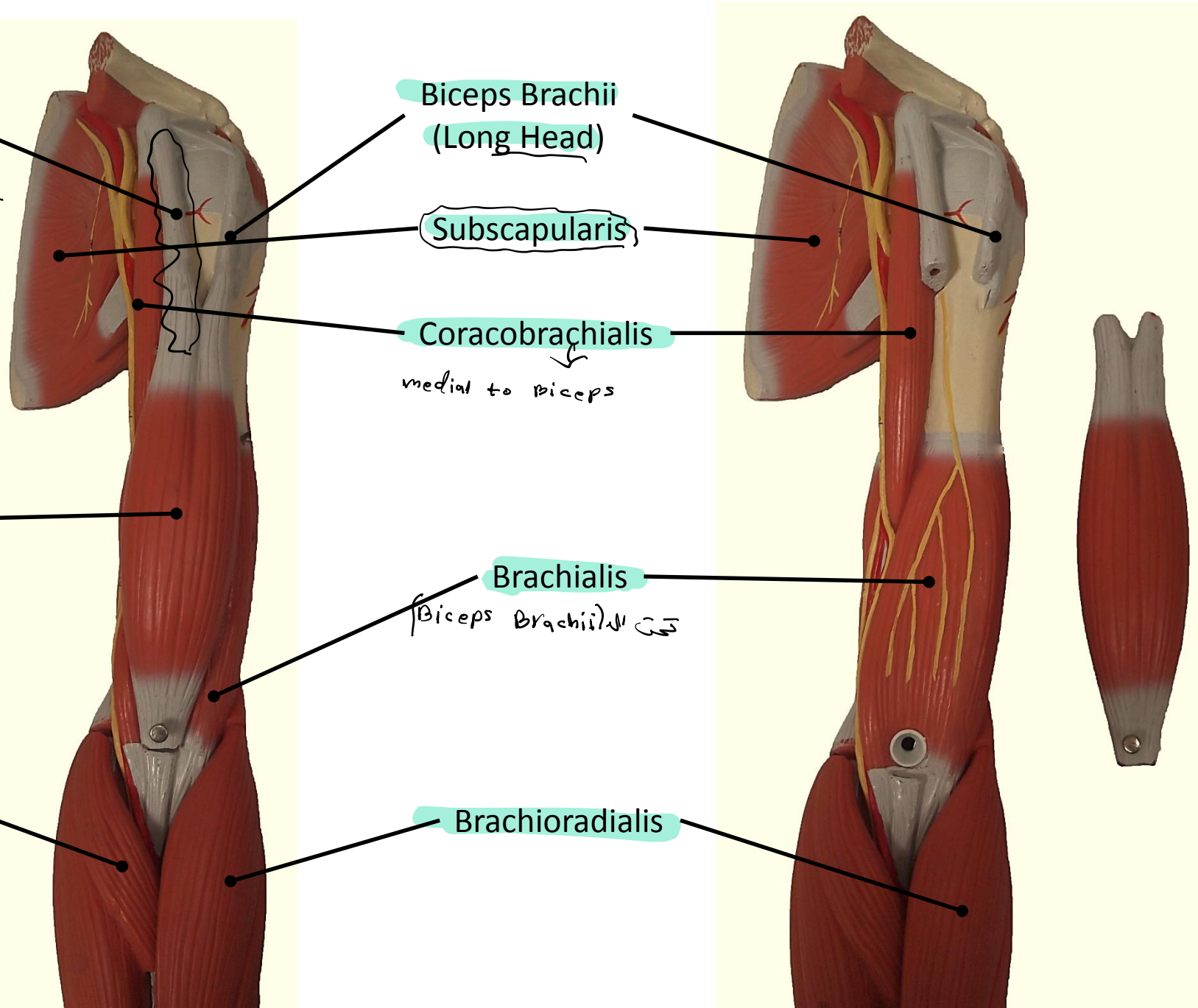

Front of forearm







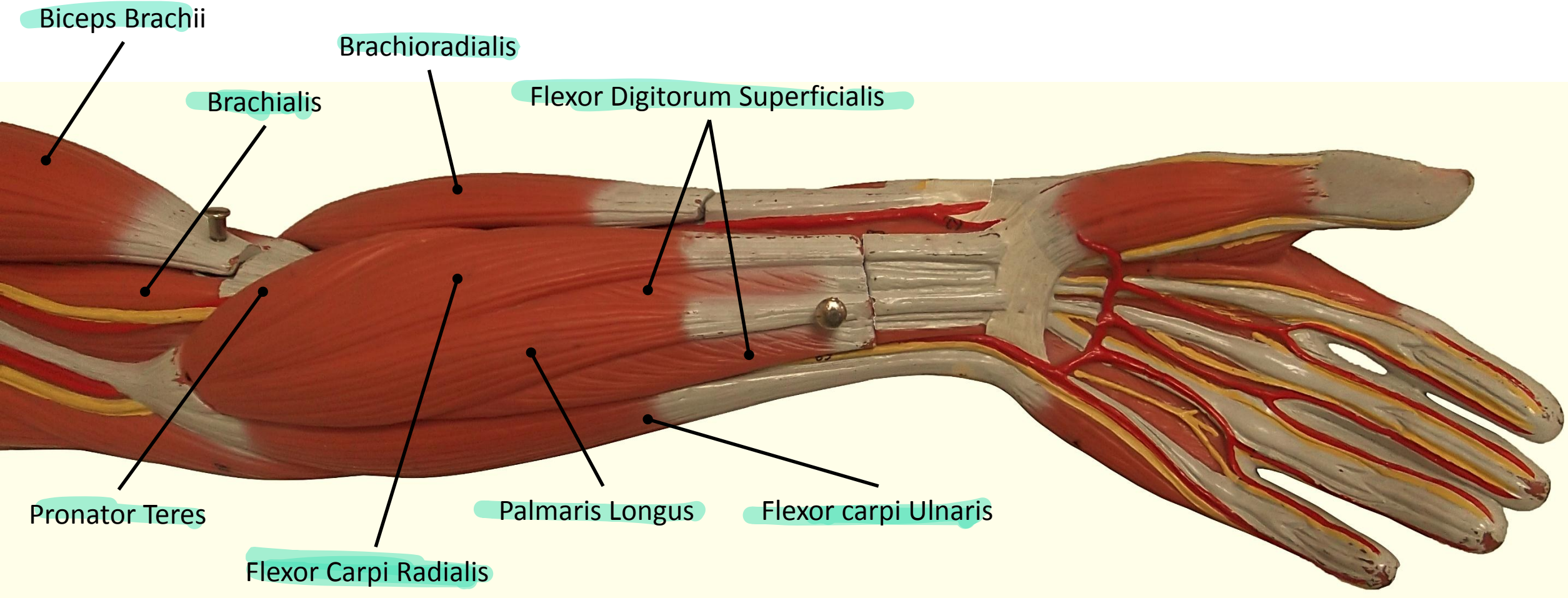

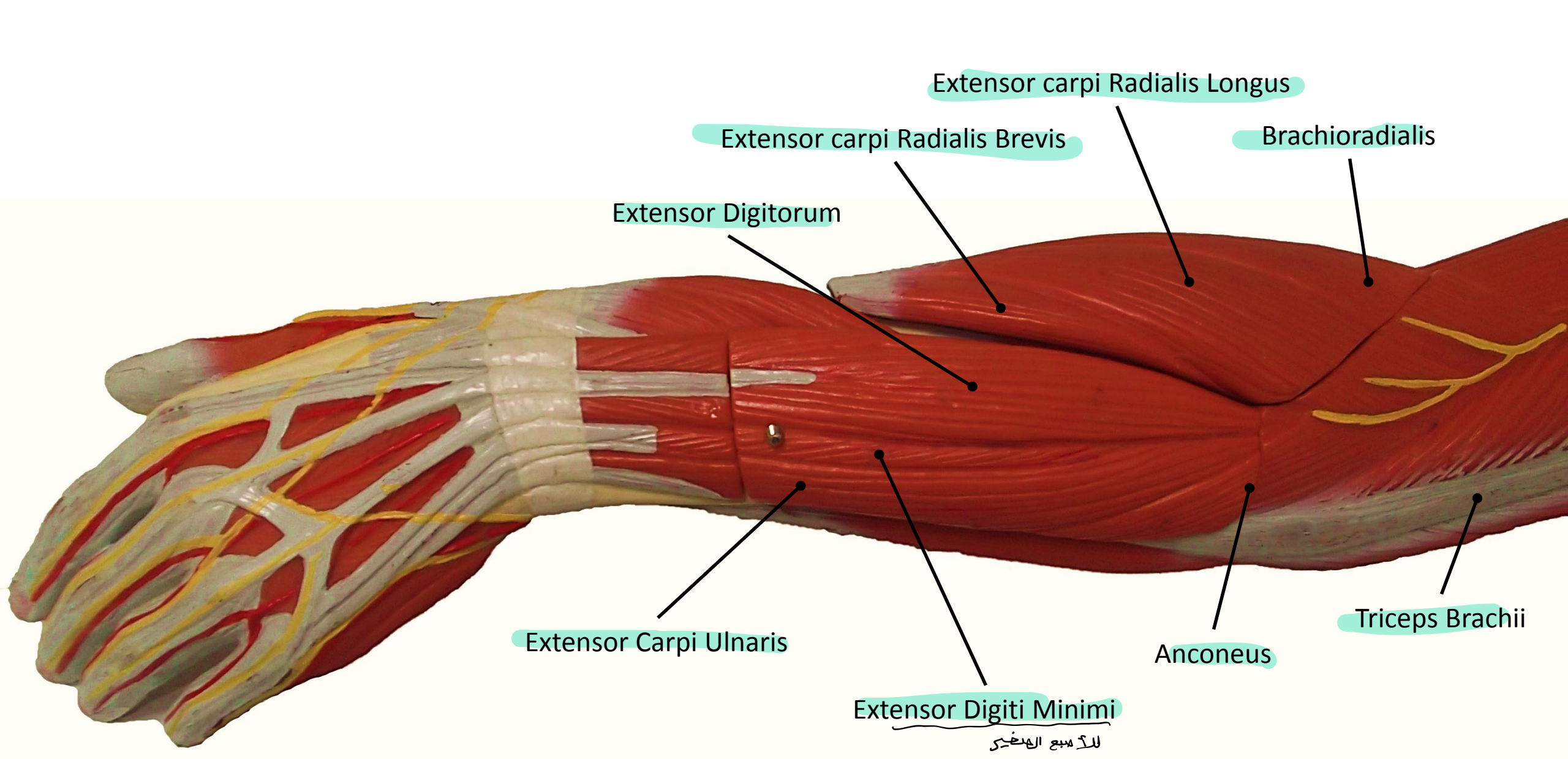

Extensor carpi Radialis Longus

Extensor carpi Radialis Brevis

Brachioradialis

Extensor Digitorum

Extensor Carpi Ulnaris

Extensor Digiti Minimi

للأصبع الصغير

Anconeus

Triceps Brachii



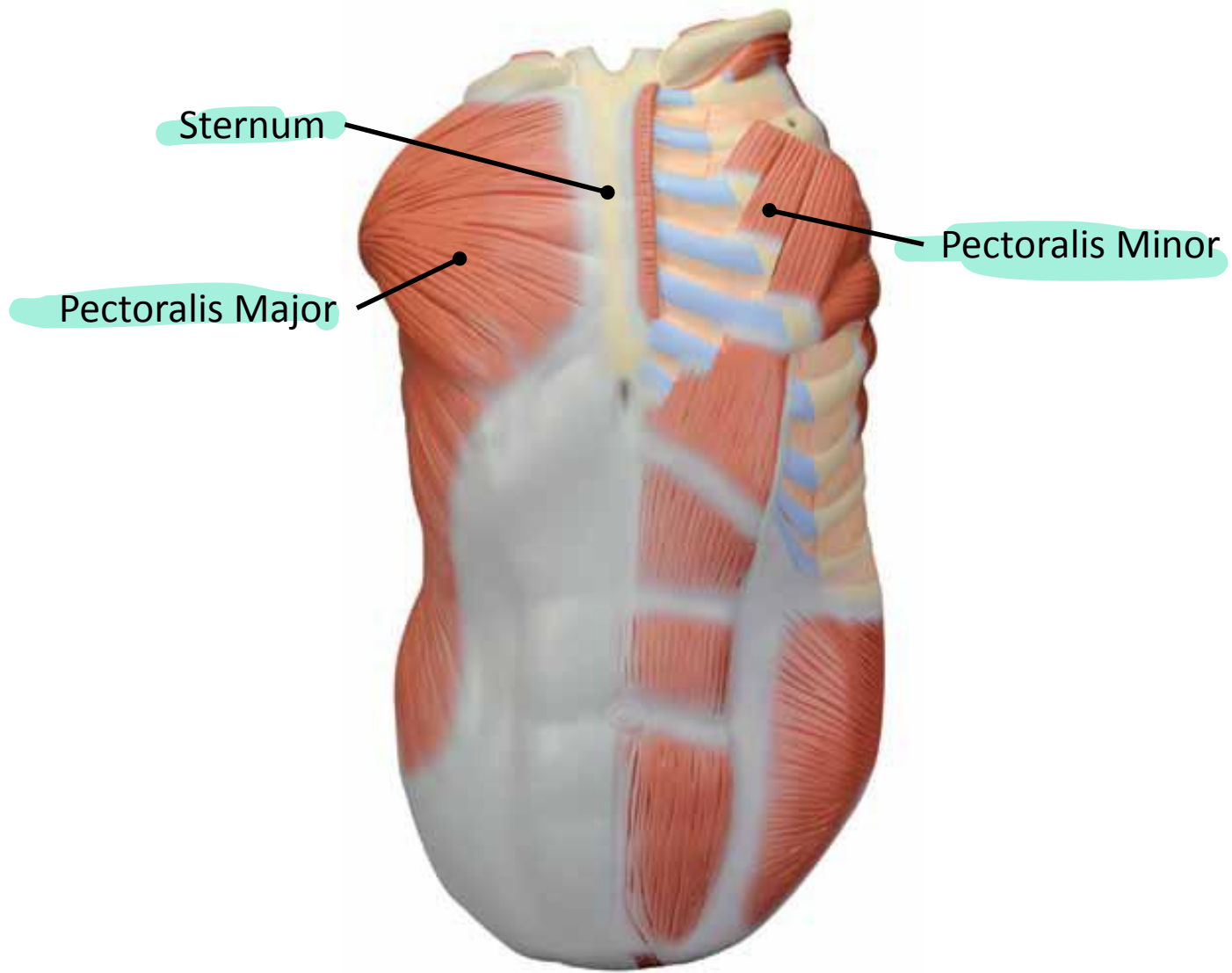

تَحْمَدُ بِاللَّهِ