



معكم خطوة بخطوة

*Anatomy
Passion*



Lecture: Anatomy "Lab 5"

Done By: Sura Jawarneh

بِسْمِ اللّٰهِ الرَّحْمٰنِ الرَّحِیْمِ

Lab 5

Muscles of Upper Limb

فرغت اللاب على شرح دكتور محمد فتحي و هذا الرابط الفيديو

<https://youtu.be/8DDdwldRzoA?si=TPMp4K3zrCHWV9DR>





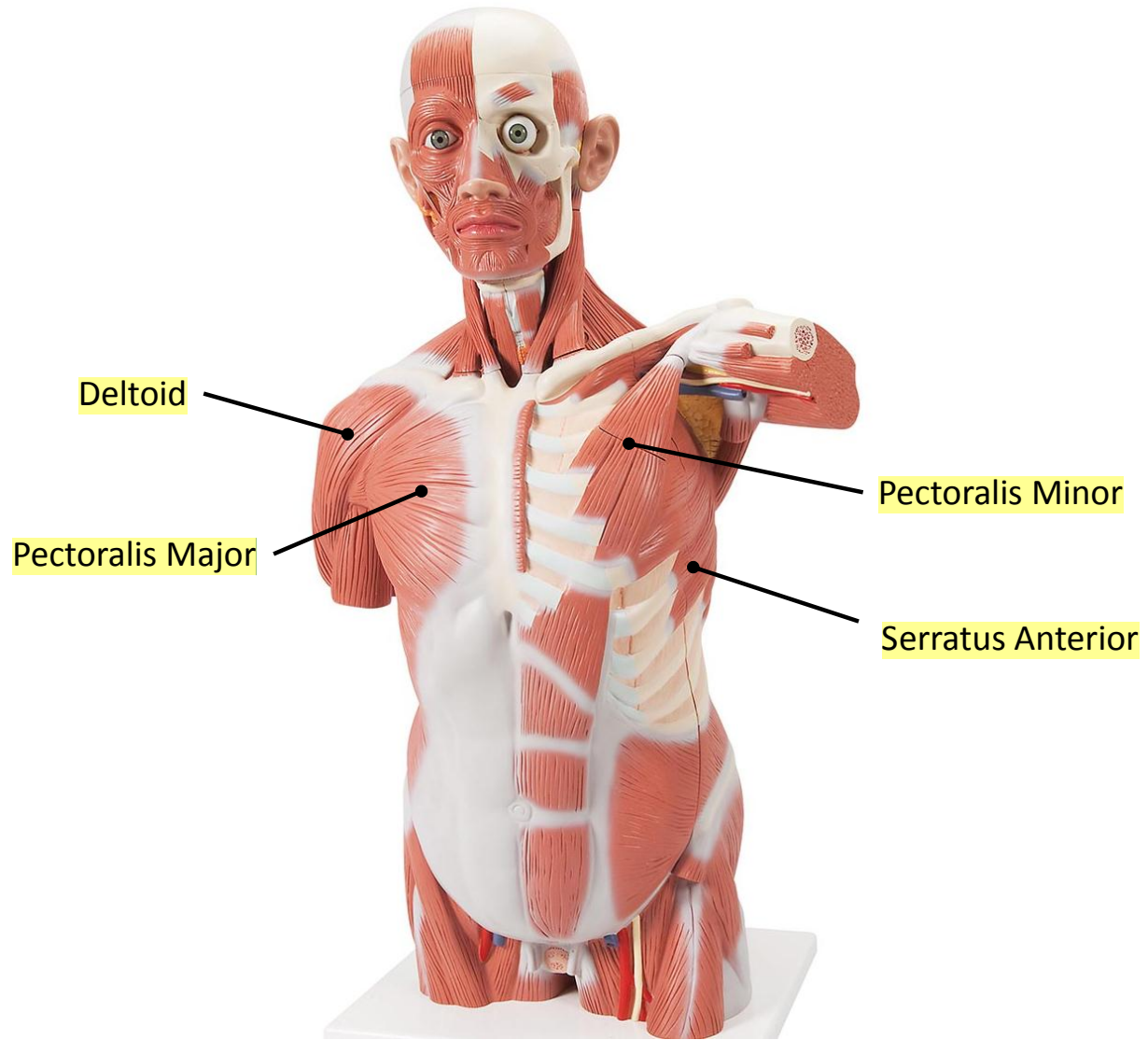

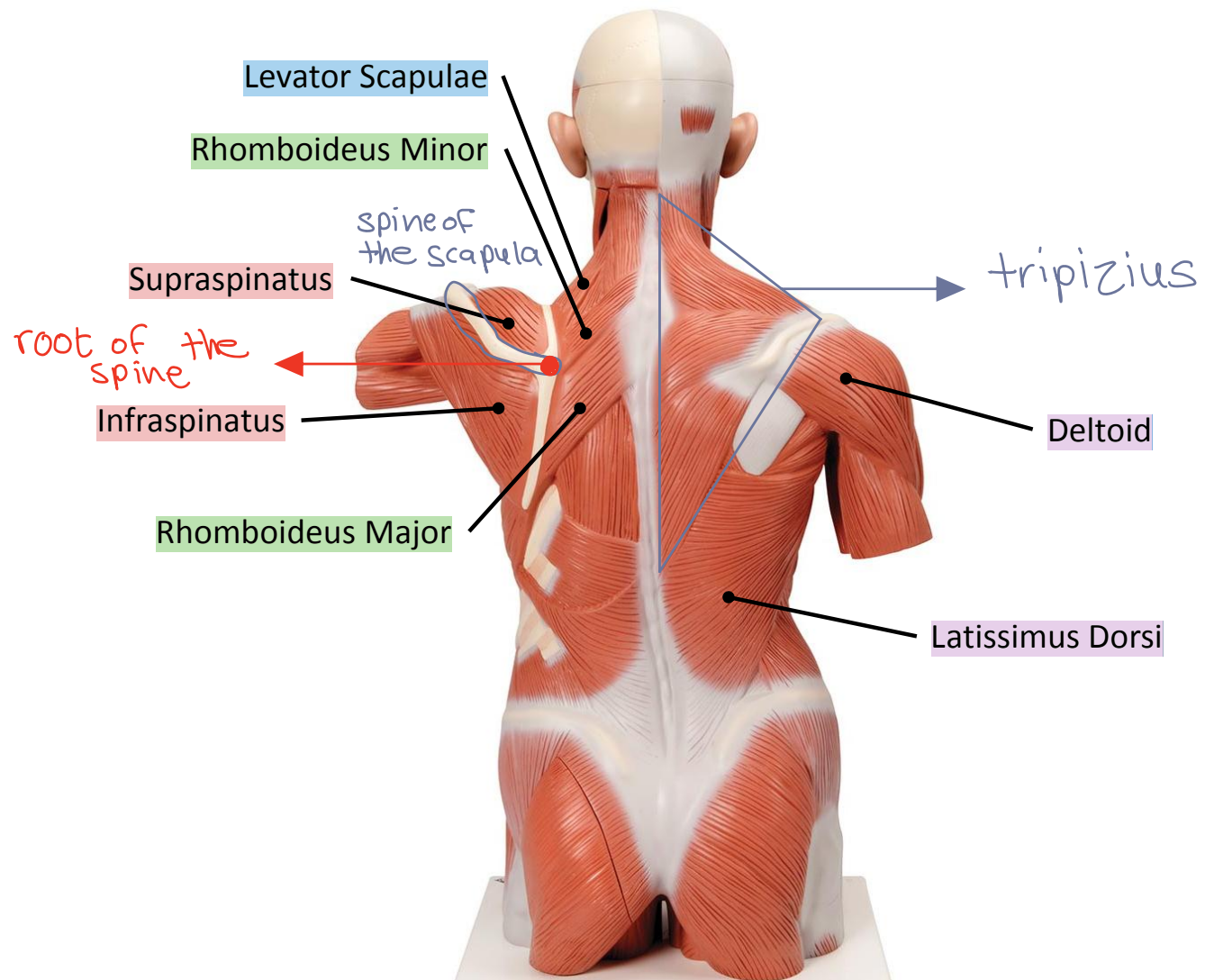

كيف عرفت (posterior view) من ال spine
posterior view
view



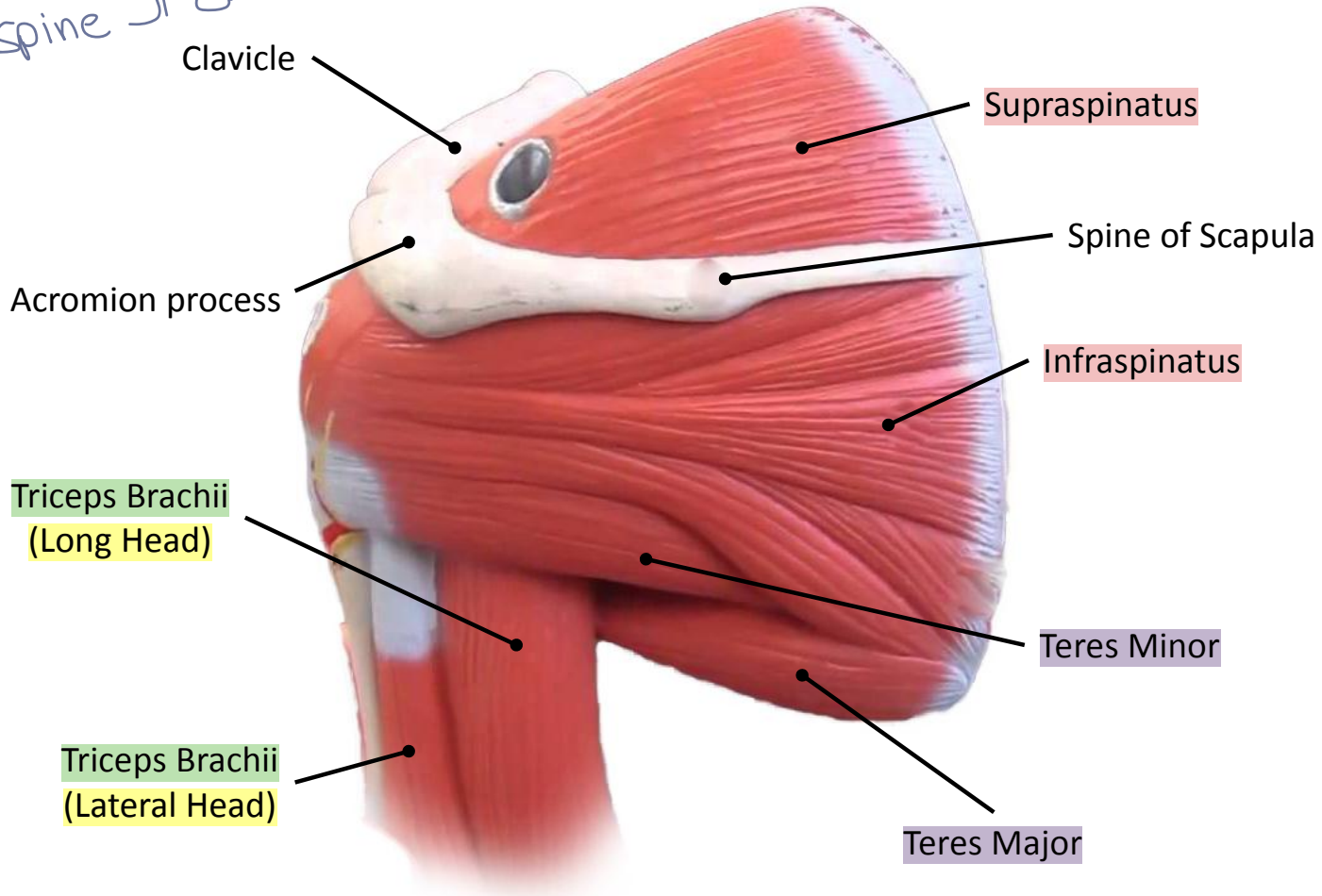

medial border

lateral border

posterior view



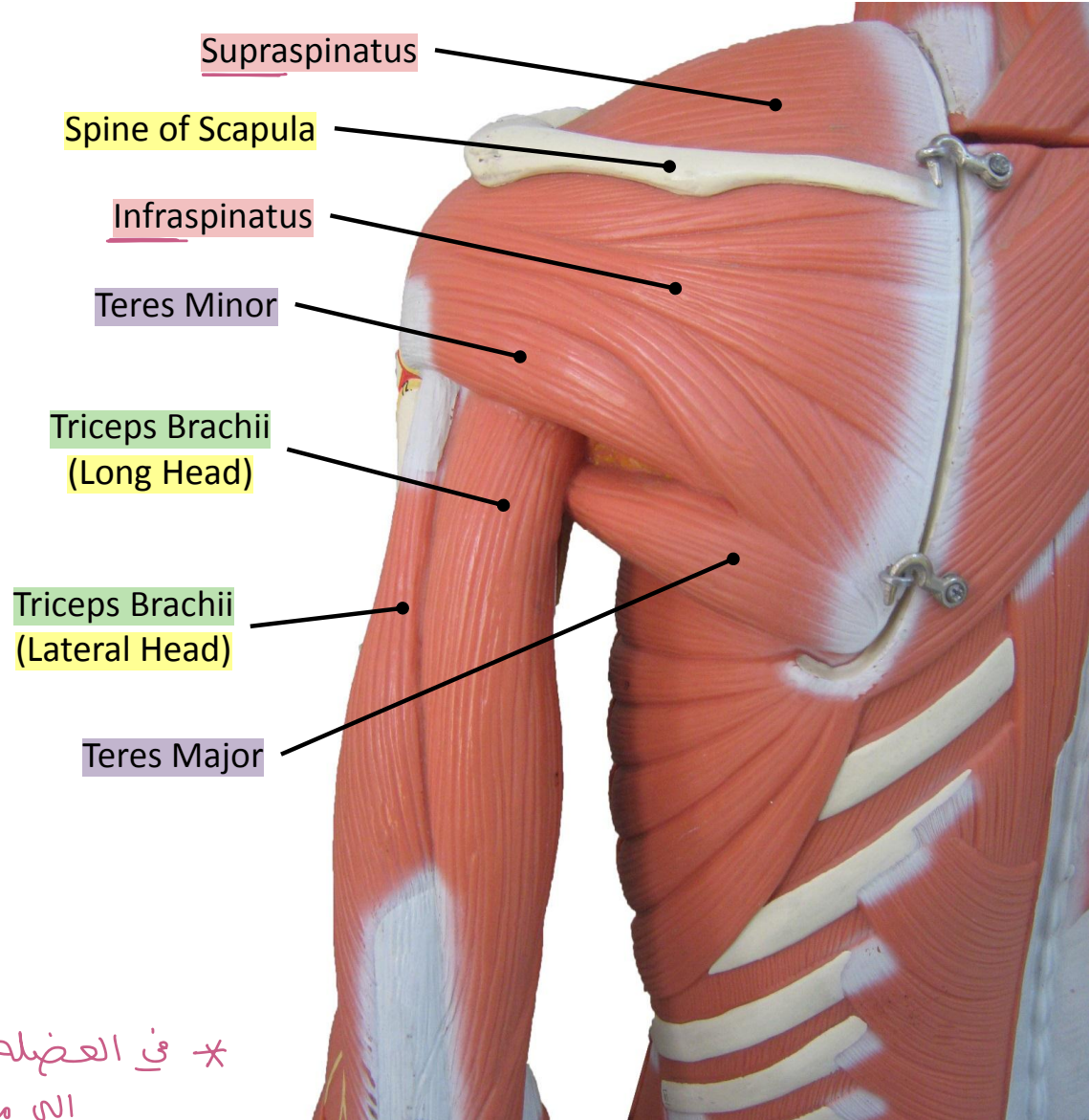

* في العضله هاي (Biceps Brachii) لازم تكذب عينك
الى مينه طويله هي او short Head

Scapula والى صبيته قصره كهي ال Long Head

Biceps Brachii
(Short Head)

Biceps Brachii
(Long Head)

Subscapularis

Coracobrachialis

Biceps Brachii

Brachialis

Tendon
of the Biceps

Pronator Teres

Flexors ال
(front of the forearm)

Brachioradialis

thumb ال
Extensors ال
(Back of the forearm)

arm

forearm





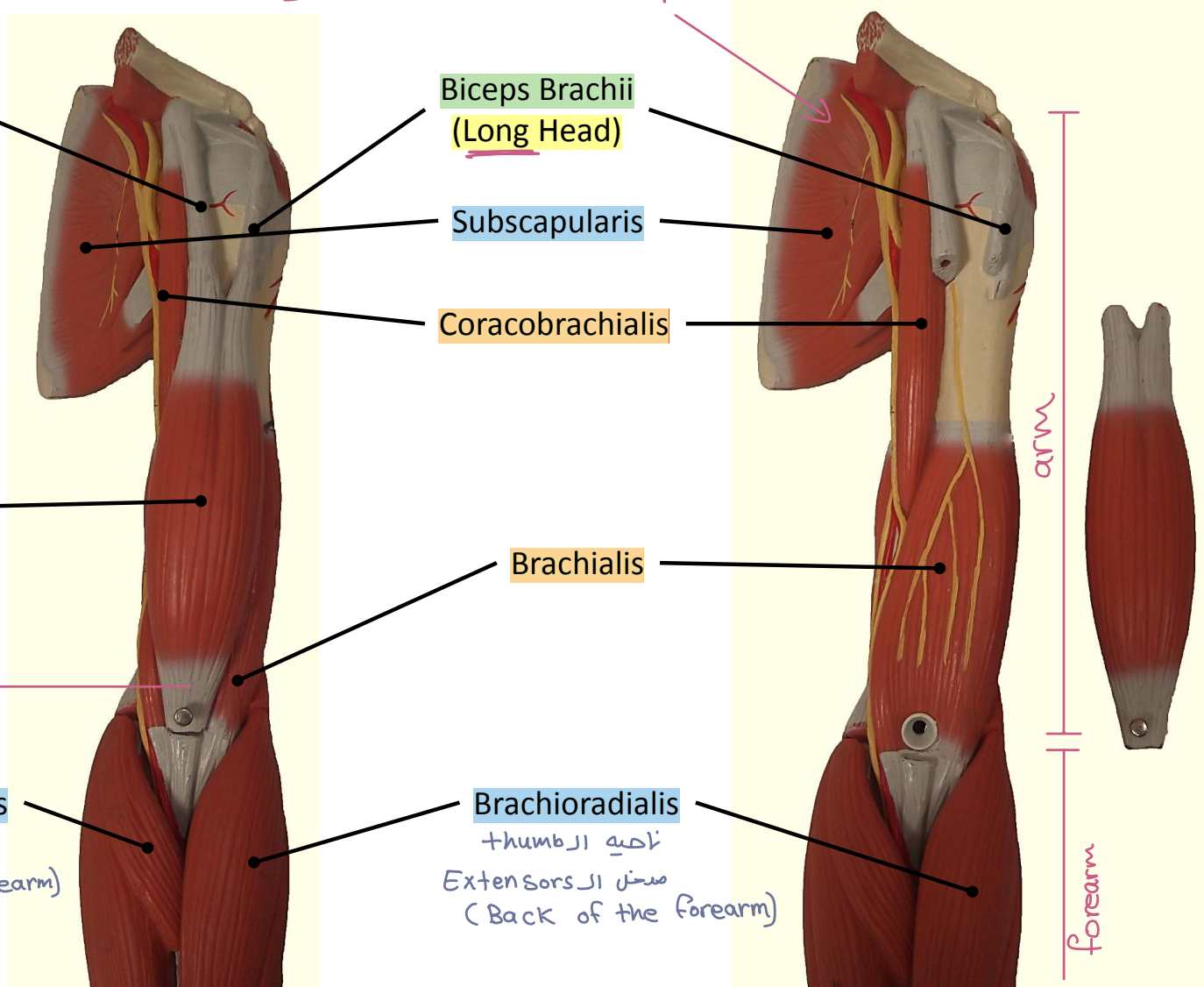

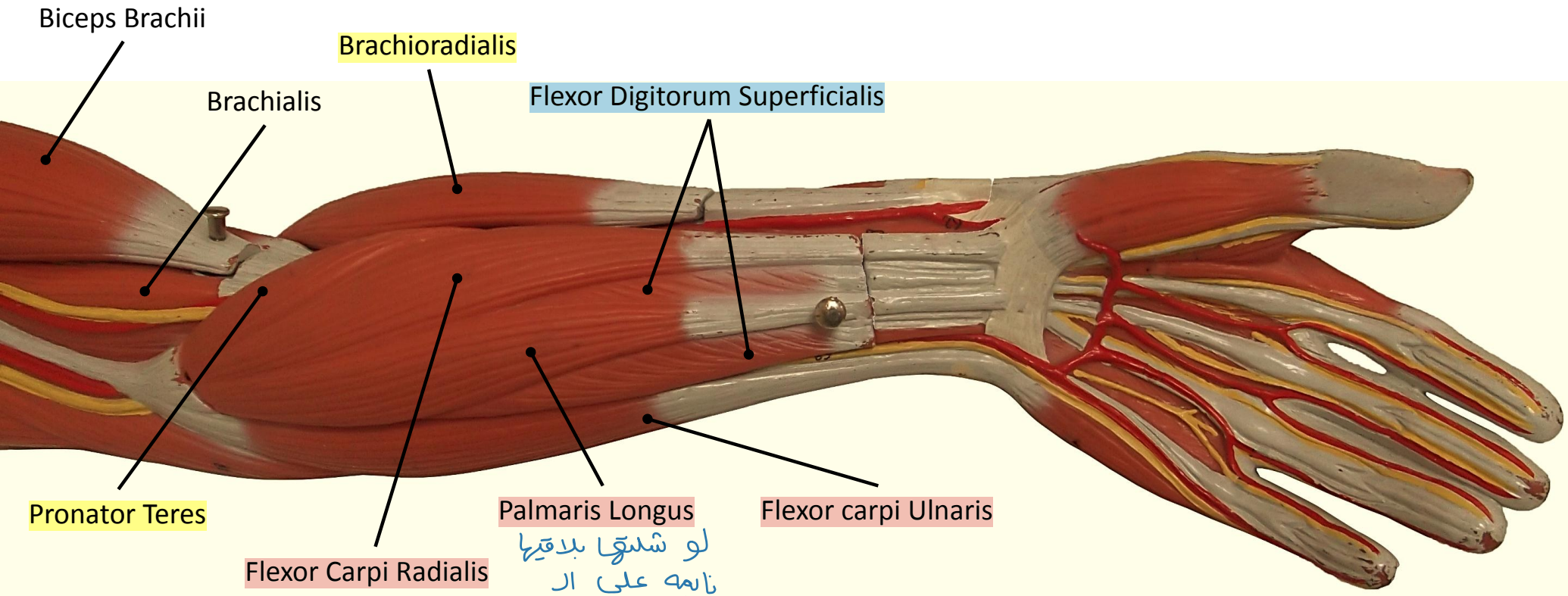

Biceps Brachii

Brachioradialis

Brachialis

Flexor Digitorum Superficialis

Pronator Teres

Flexor Carpi Radialis

Palmaris Longus

Flexor carpi Ulnaris

لو شنتو بلاقي
تايمه على ال

Flexor Digitorum superficialis

lateral
↓
medial



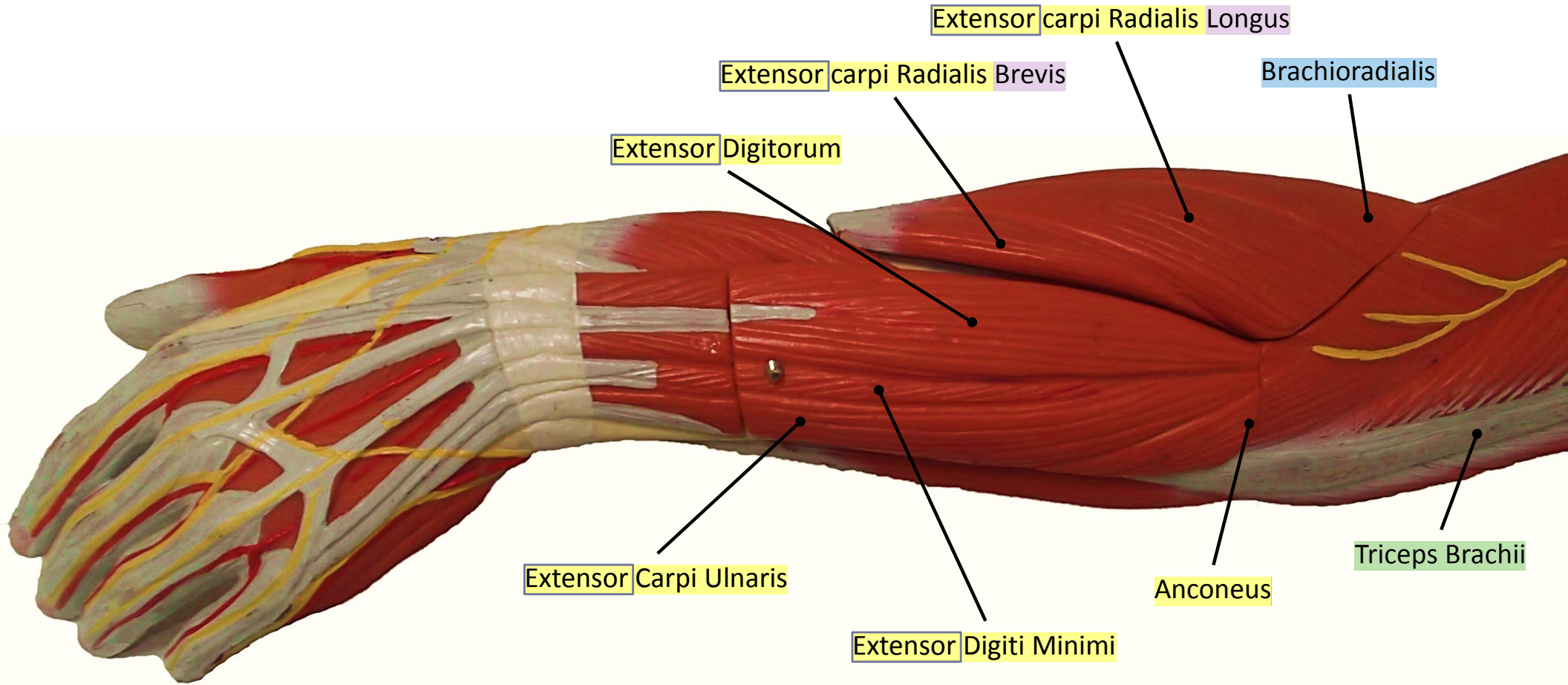

Extensor carpi Radialis Longus

Extensor carpi Radialis Brevis

Brachioradialis

Extensor Digitorum

Extensor Carpi Ulnaris

Extensor Digiti Minimi

Anconeus

Triceps Brachii

lateral
↓
medial

