# Lab 6

**Muscles of lower &  
Muscles of head and neck**



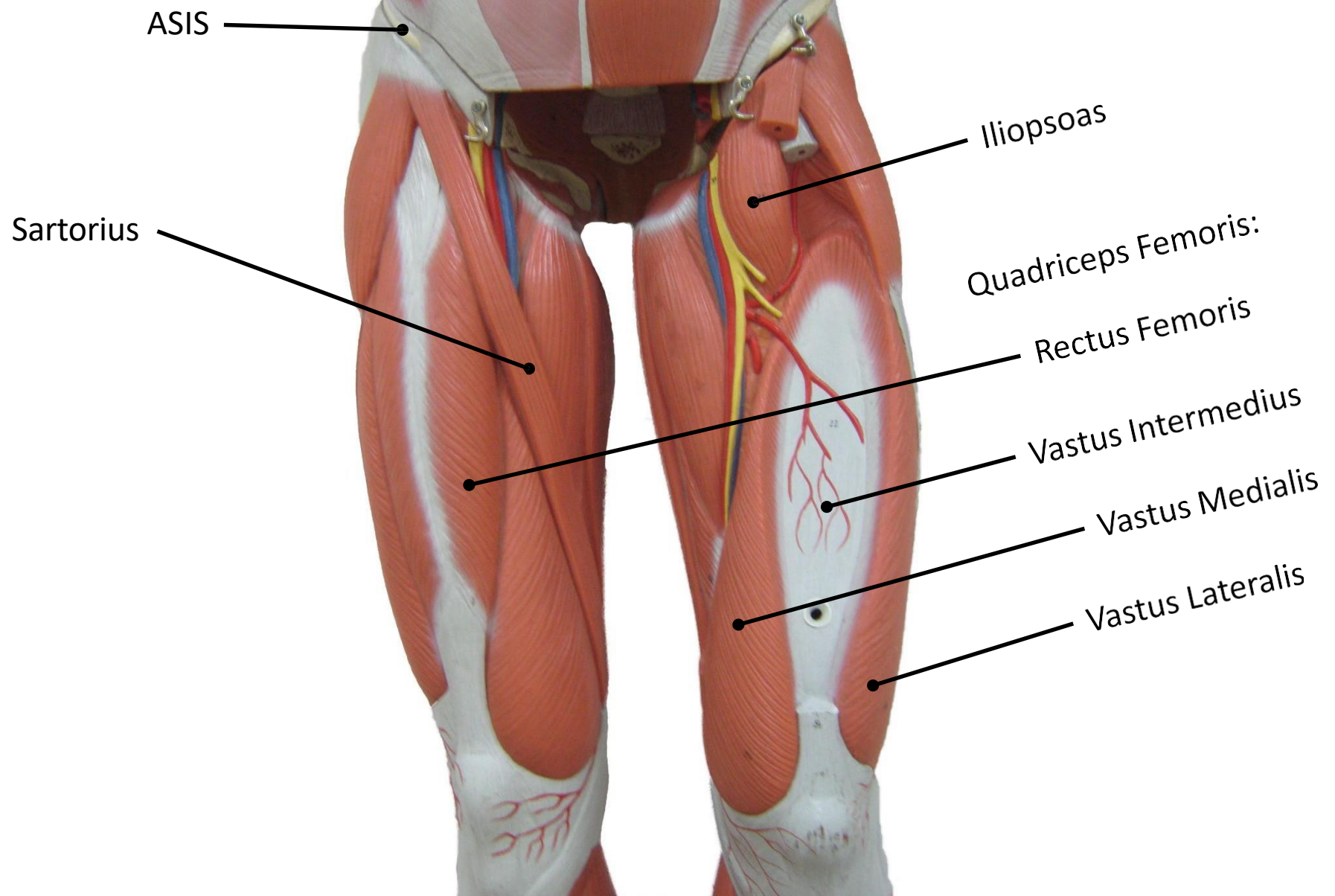

ASIS

Sartorius

Iliopsoas

Quadriceps Femoris:

Rectus Femoris

Vastus Intermedius

Vastus Medialis

Vastus Lateralis



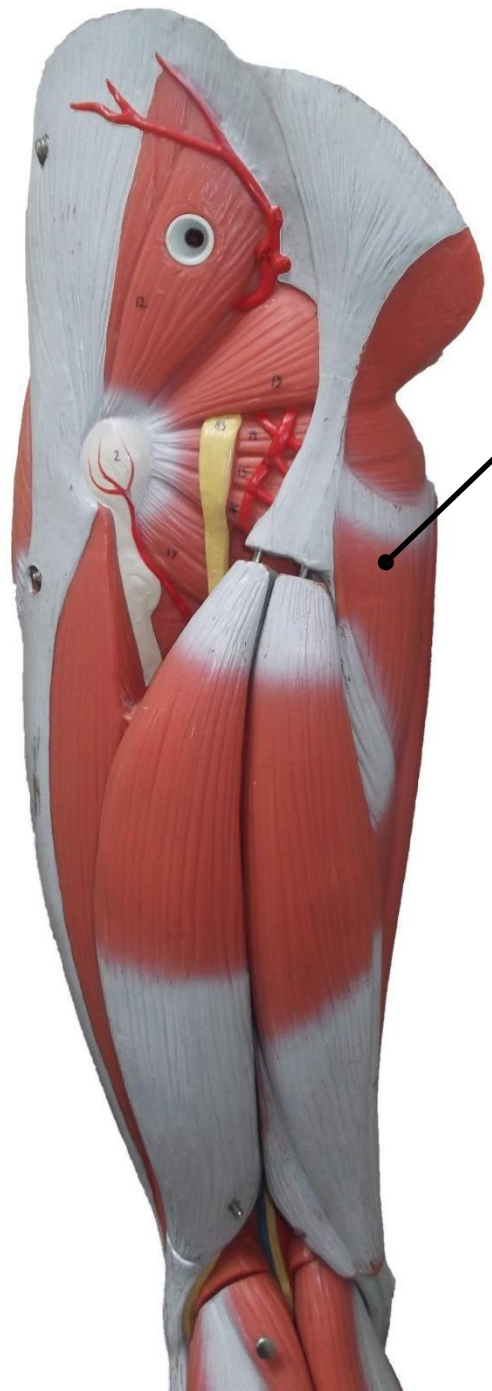

Adductor Magnus



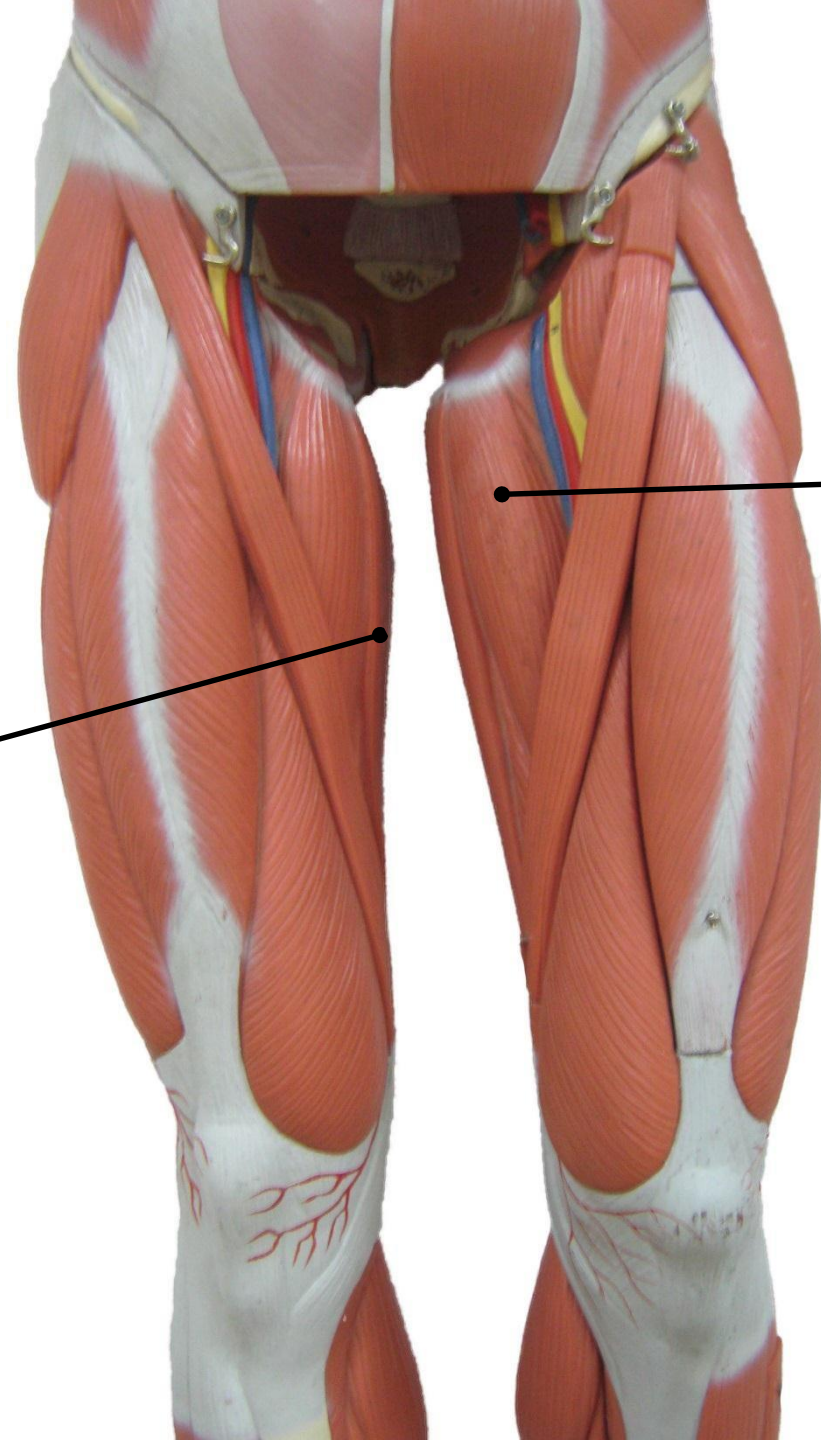

Adductor Longus

Gracilis









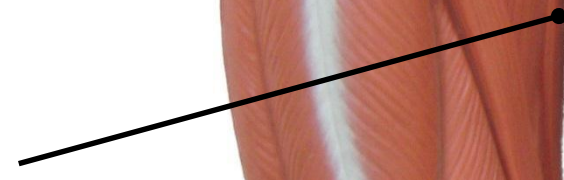

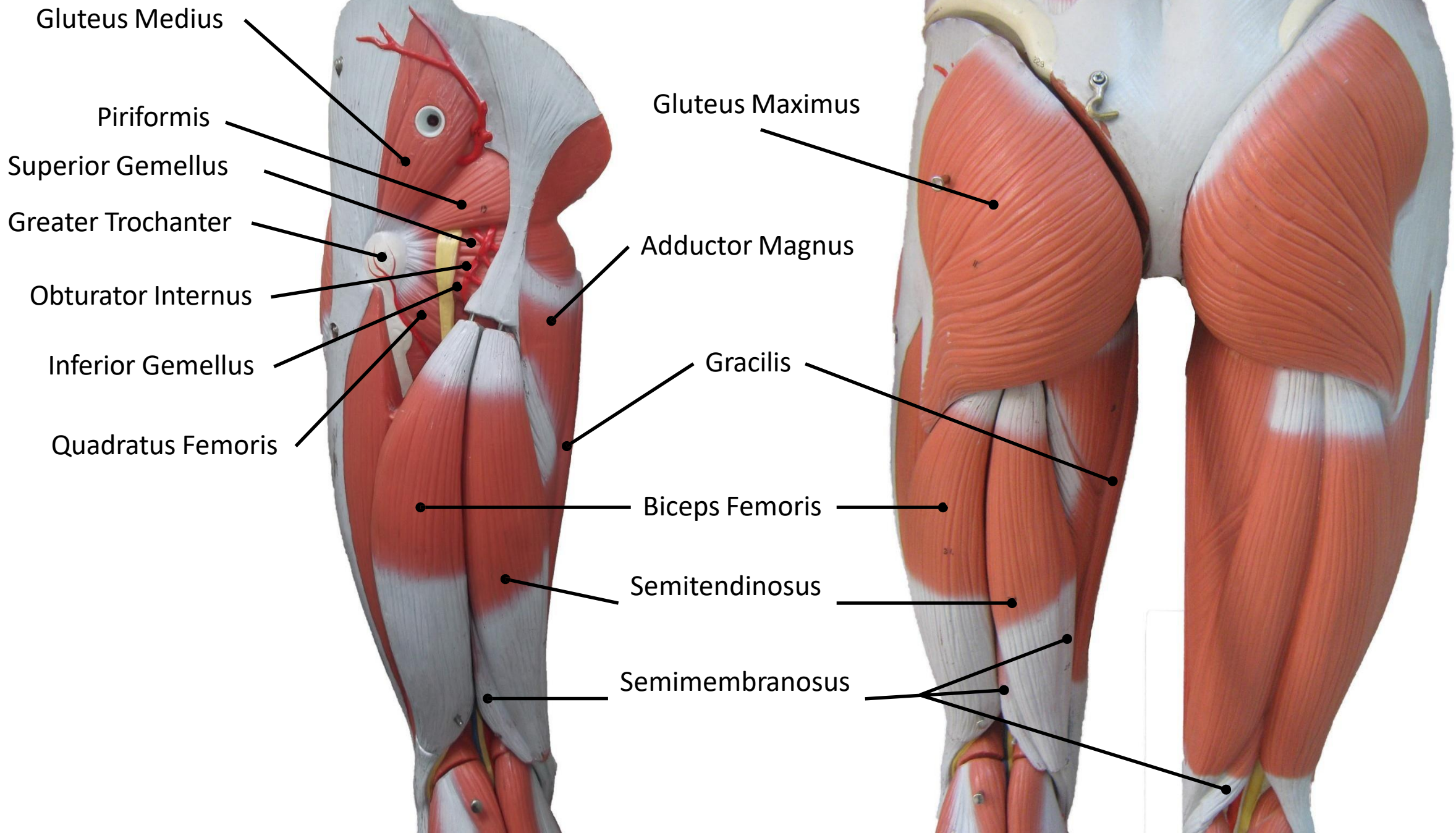

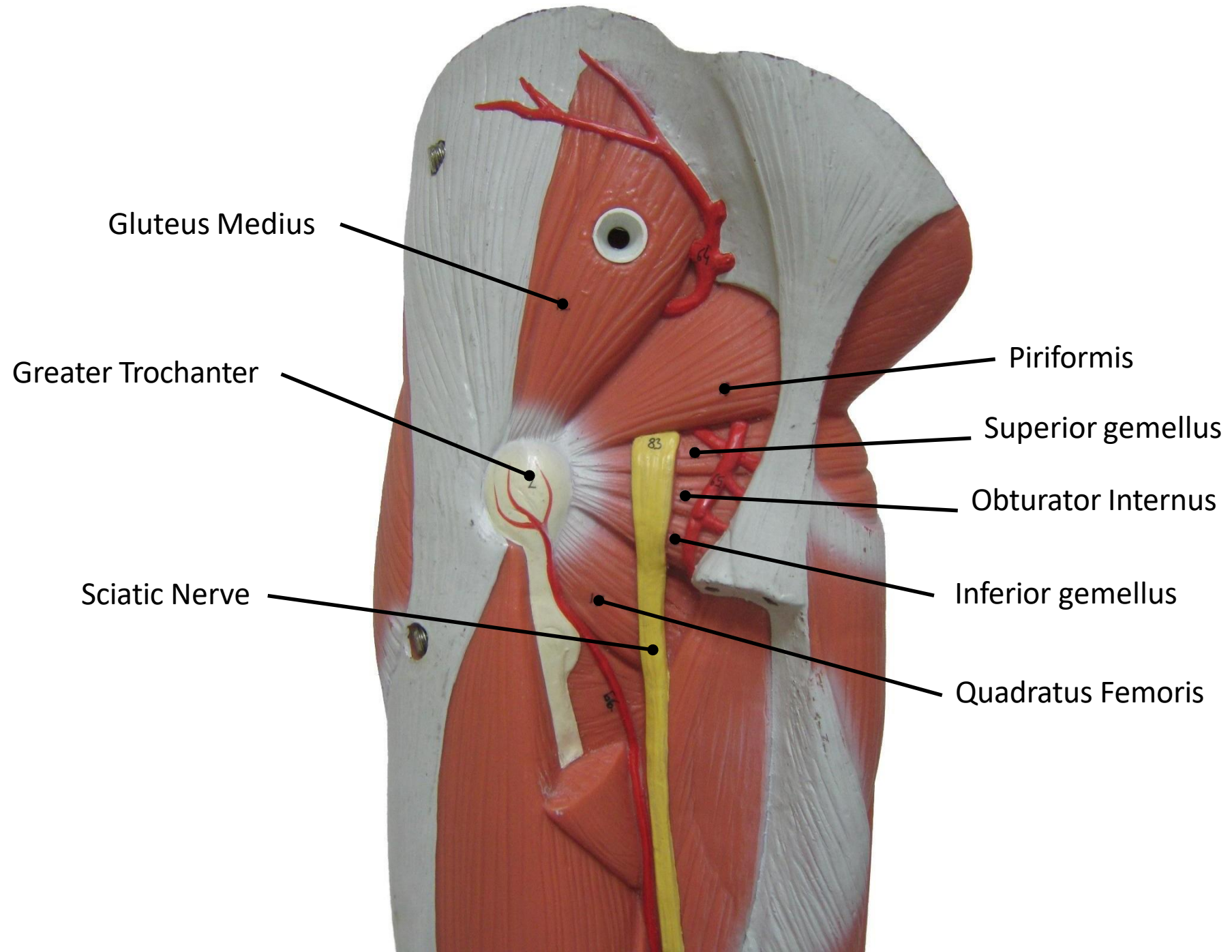

Gluteus Medius

Greater Trochanter

Sciatic Nerve

Piriformis

Superior gemellus

Obturator Internus

Inferior gemellus

Quadratus Femoris









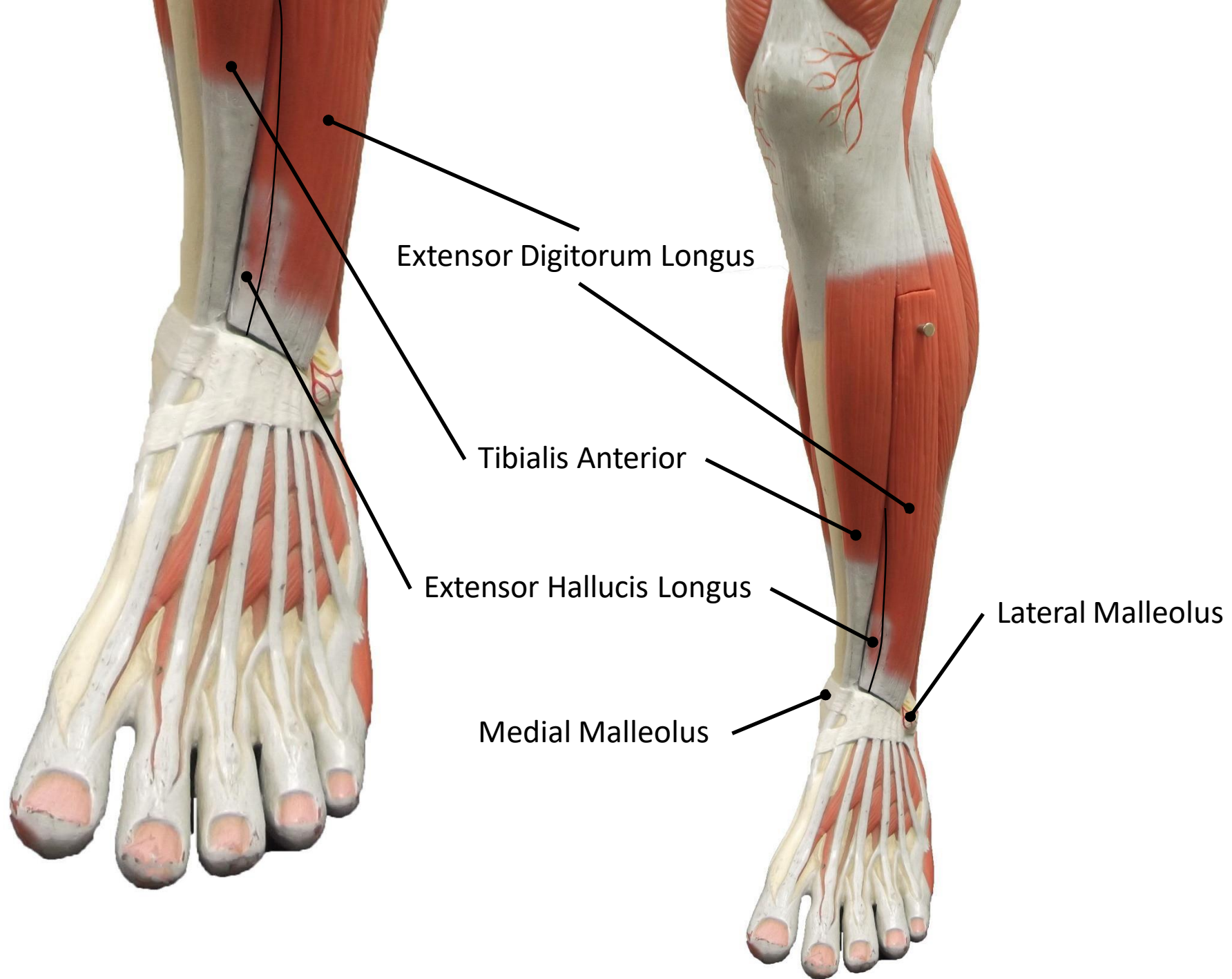

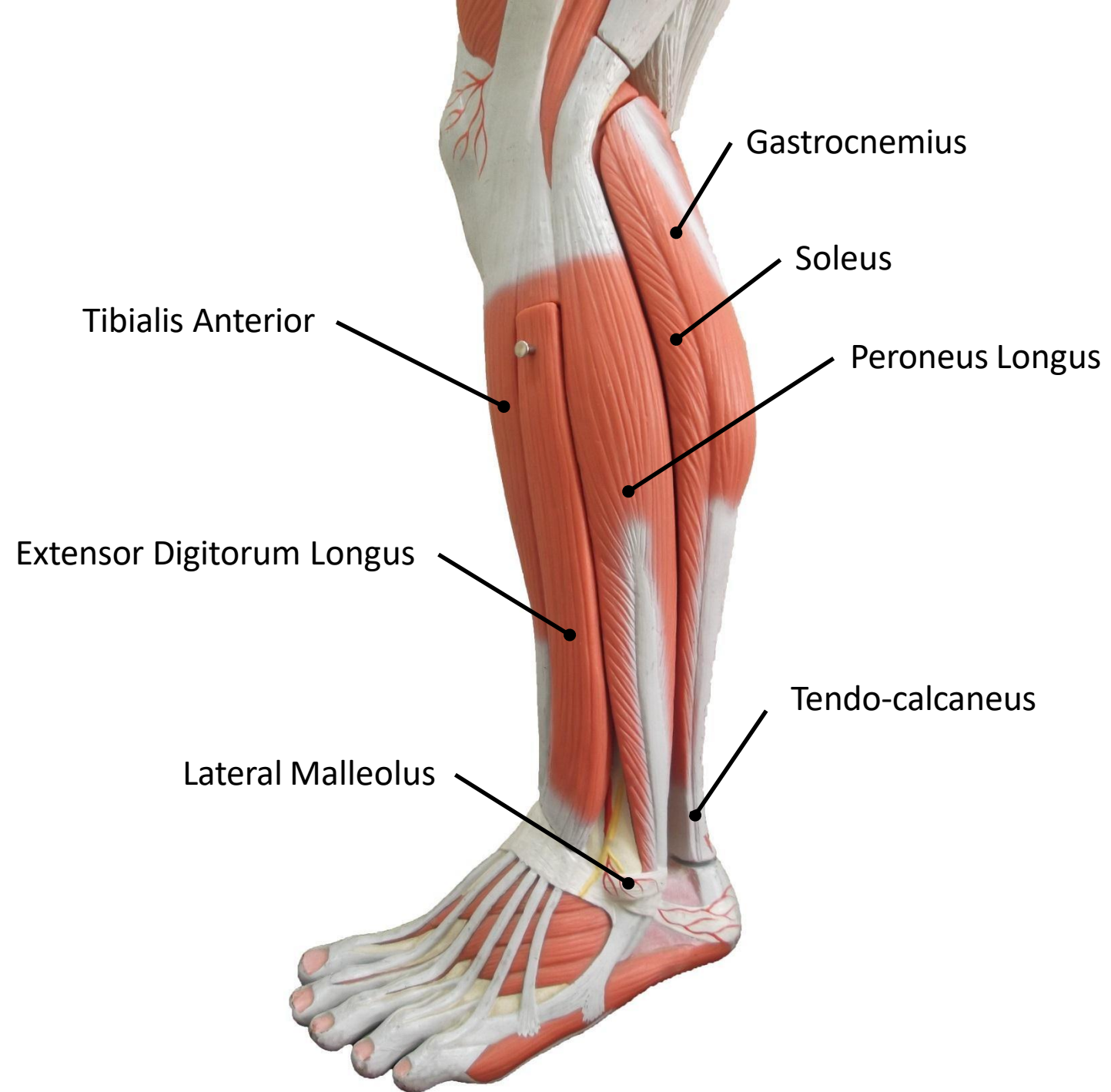

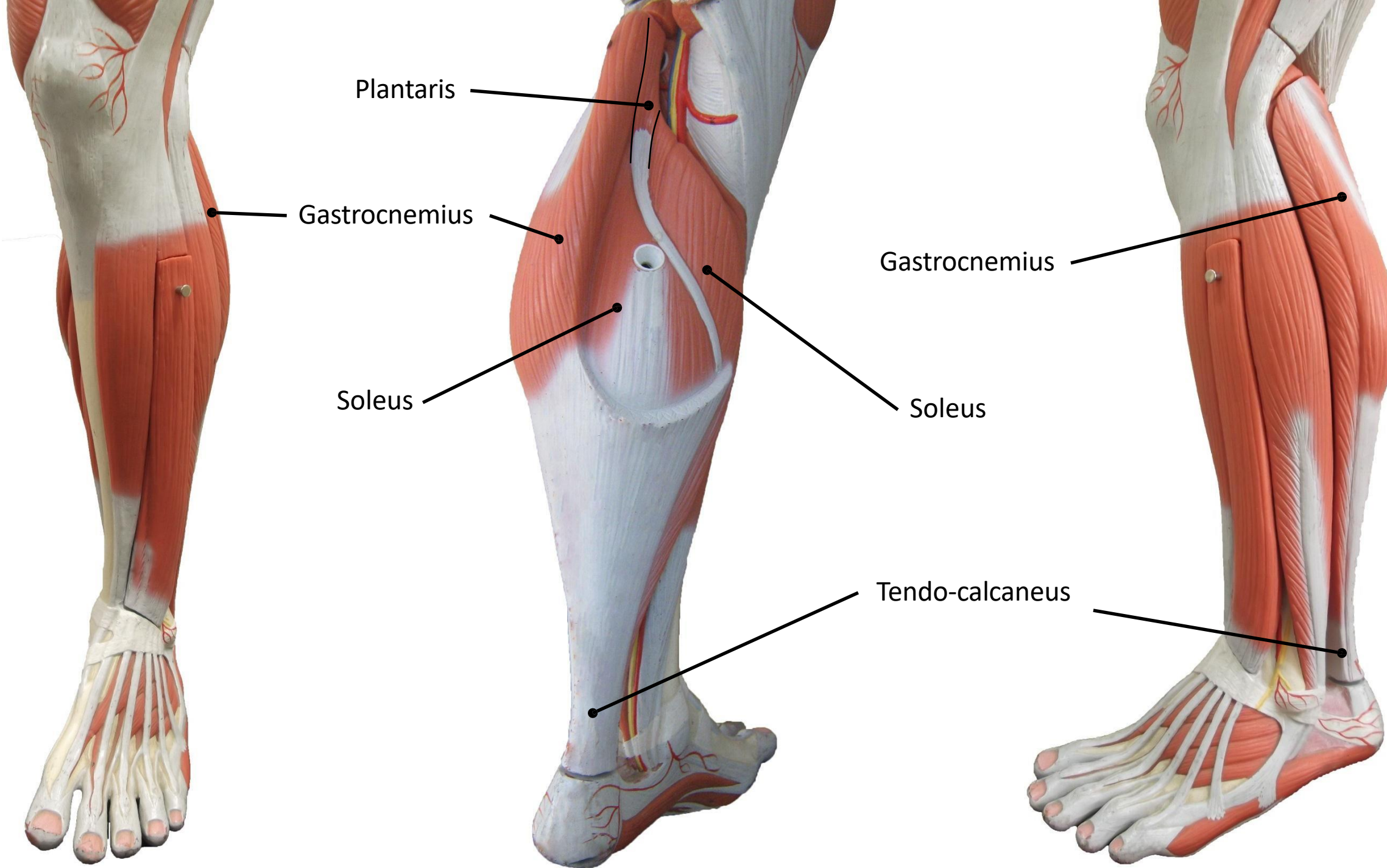

Plantaris

Gastrocnemius

Soleus

Gastrocnemius

Soleus

Tendo-calcaneus



Gastrocnemius  
(Lateral Head)

Gastrocnemius  
(Medial Head)

Peroneus Longus

Tendo-calcaneus

Medial Malleolus





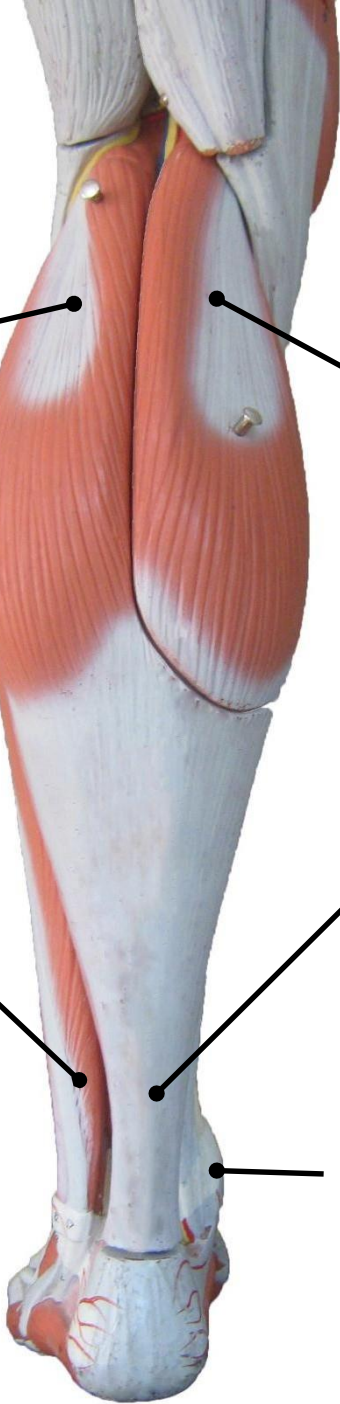

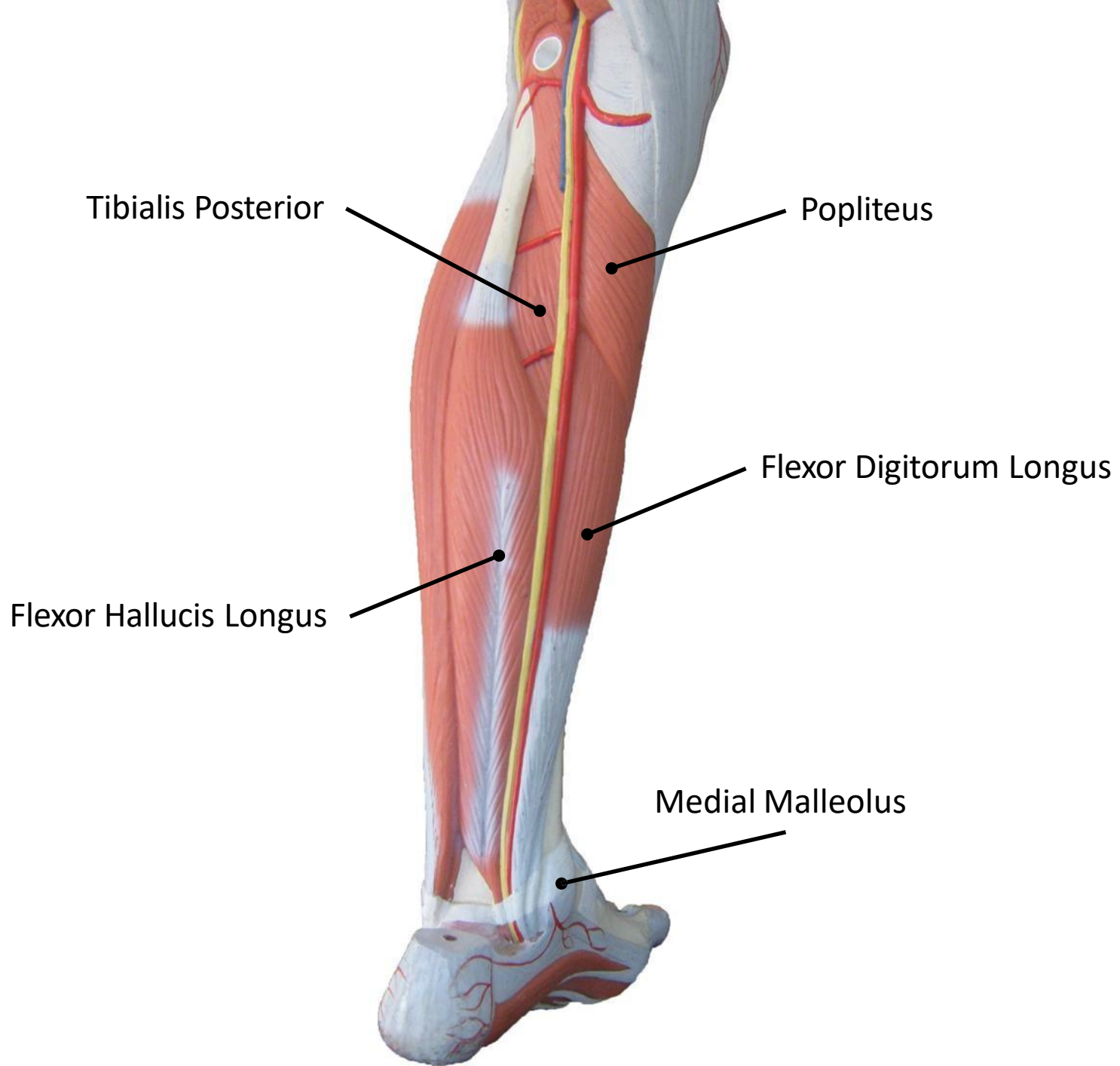

# Muscles of Head & Neck





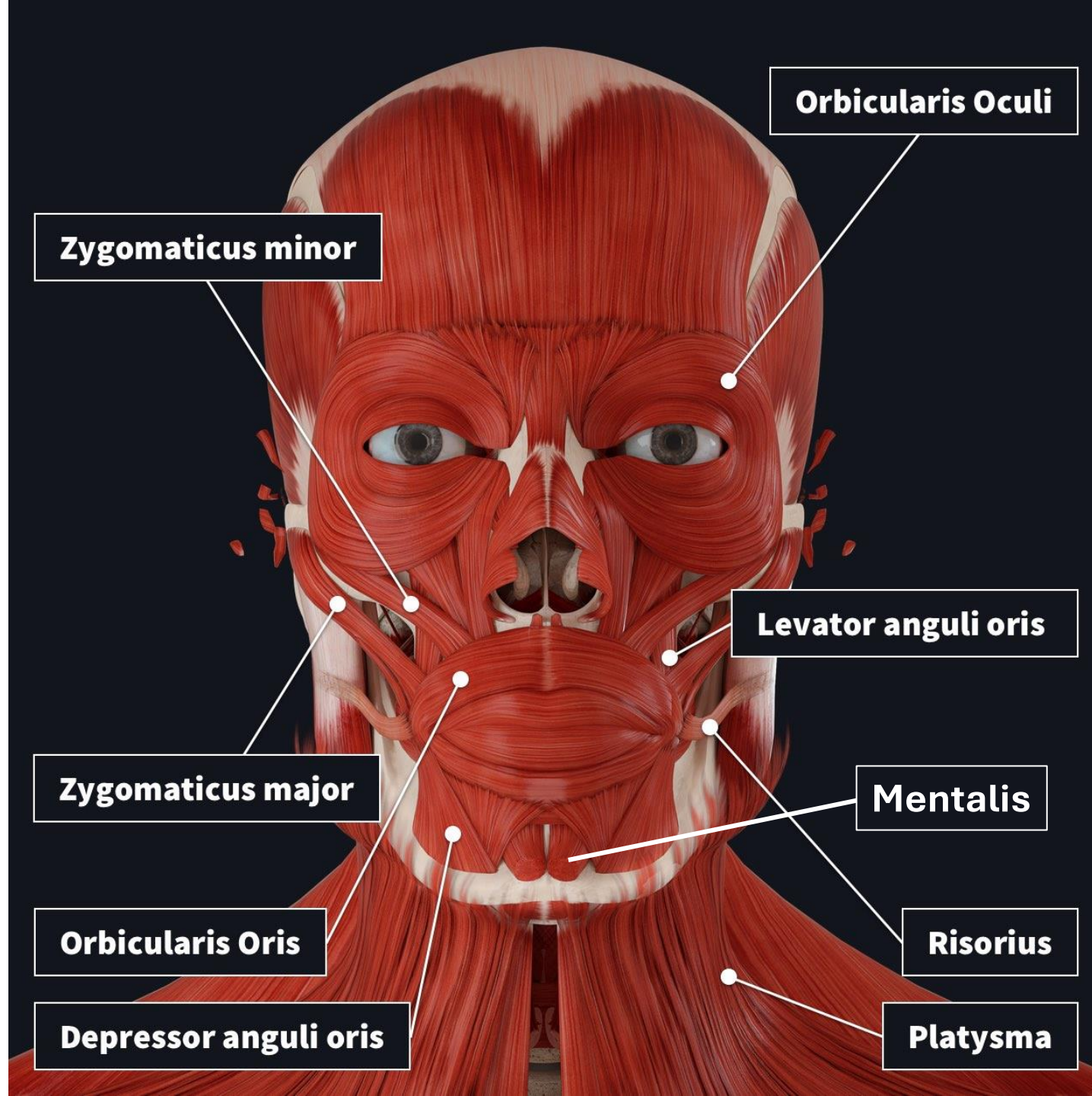

**Orbicularis Oculi**

**Zygomaticus minor**

**Levator anguli oris**

**Zygomaticus major**

**Mentalis**

**Orbicularis Oris**

**Risorius**

**Depressor anguli oris**

**Platysma**

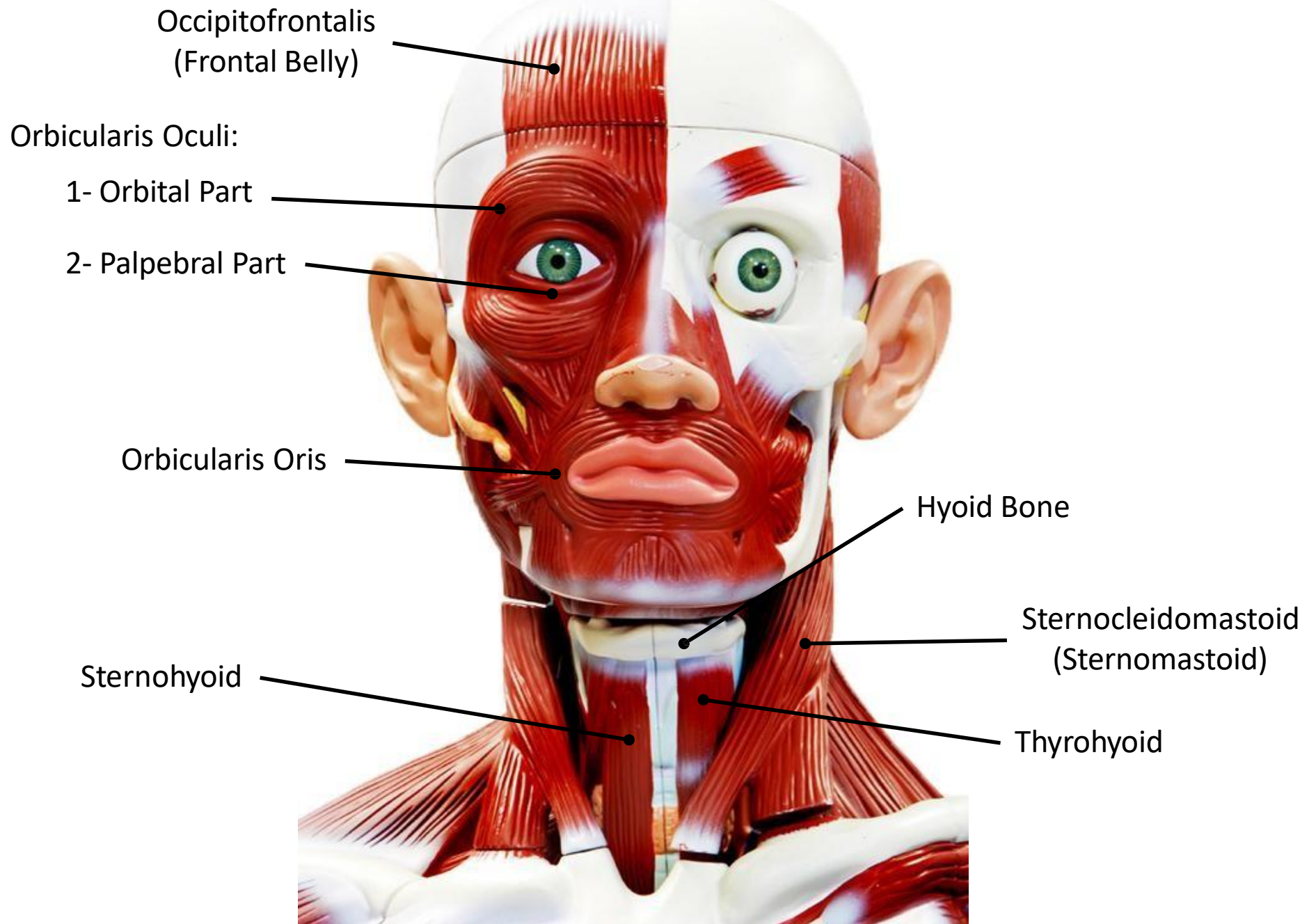

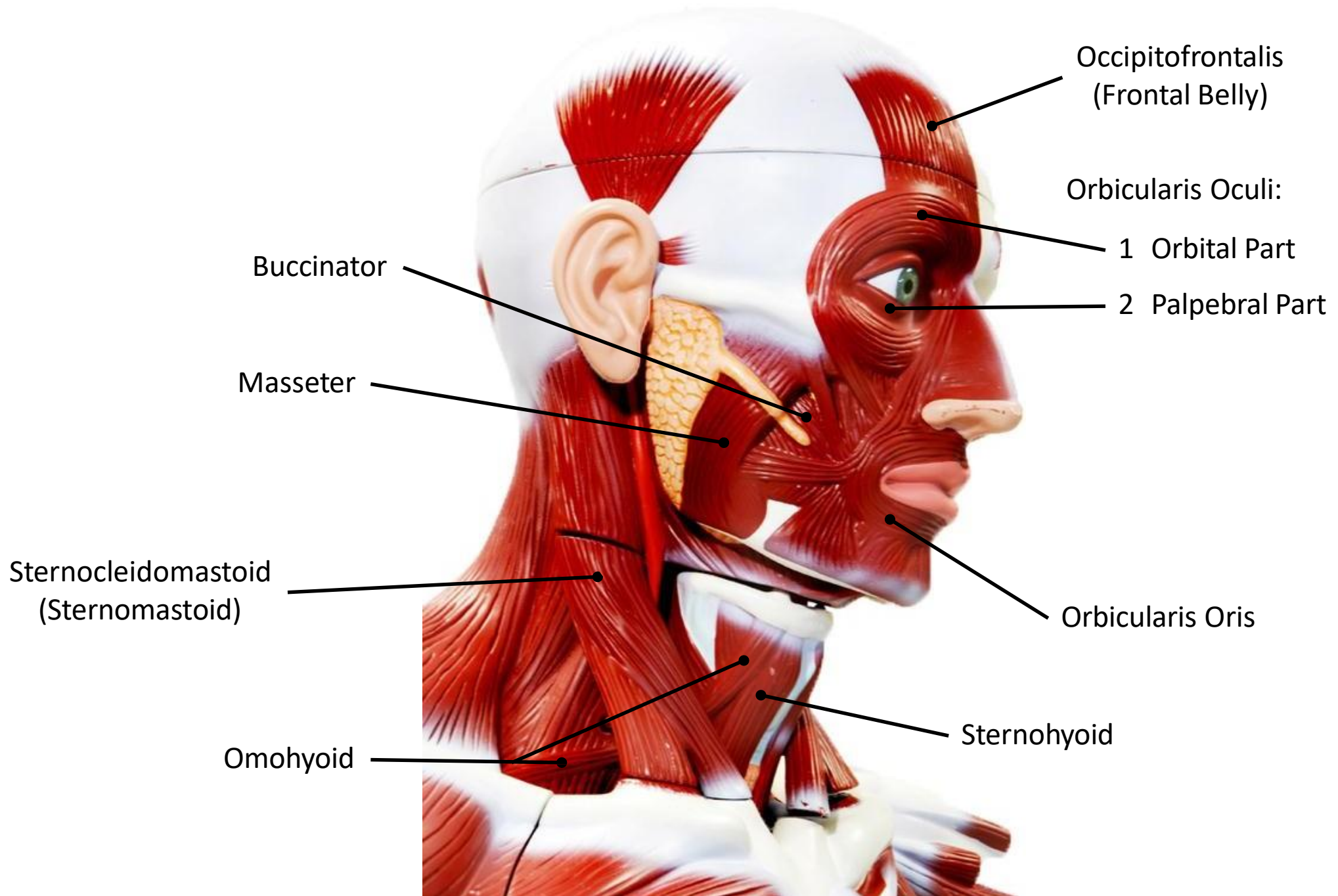

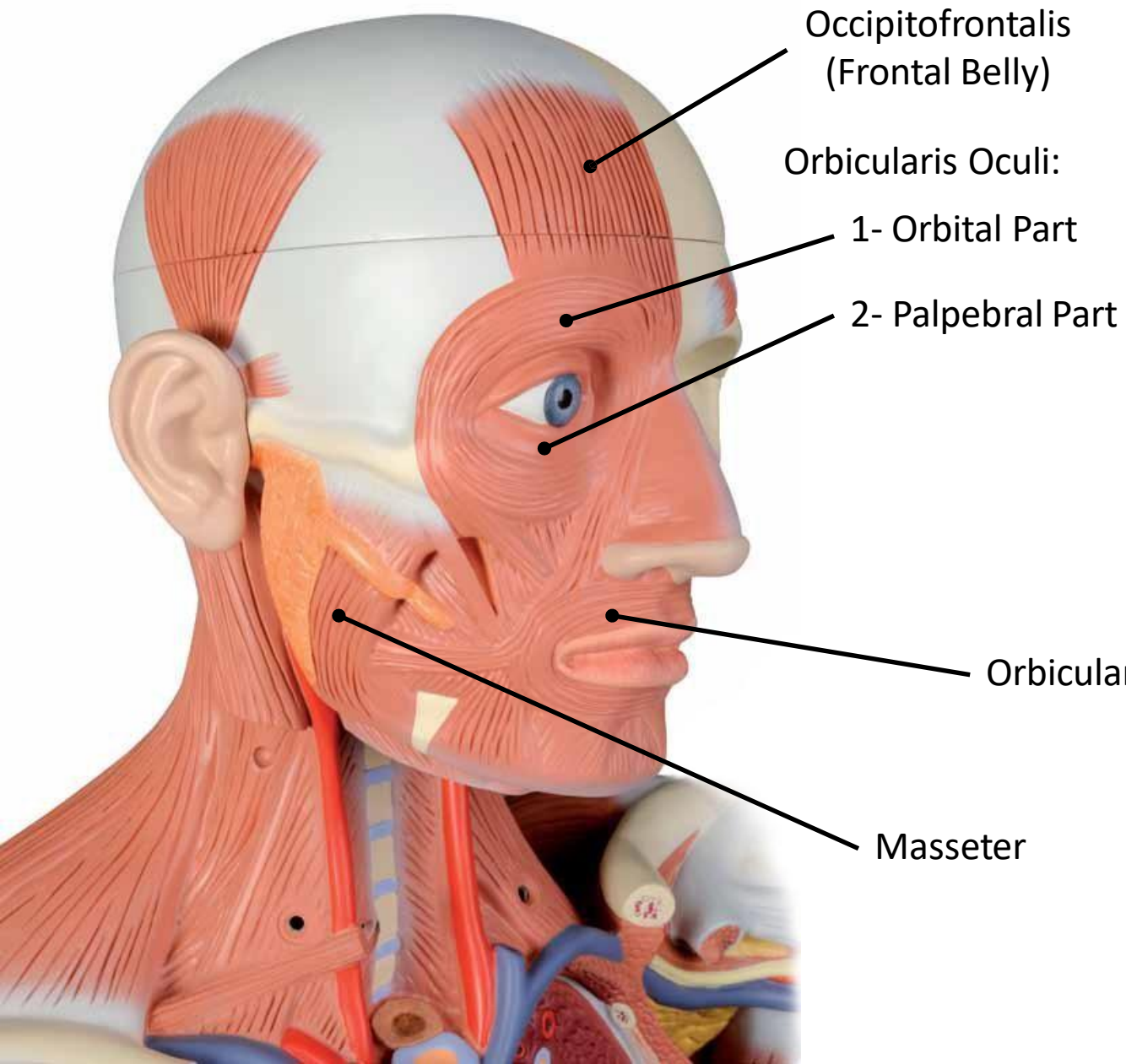

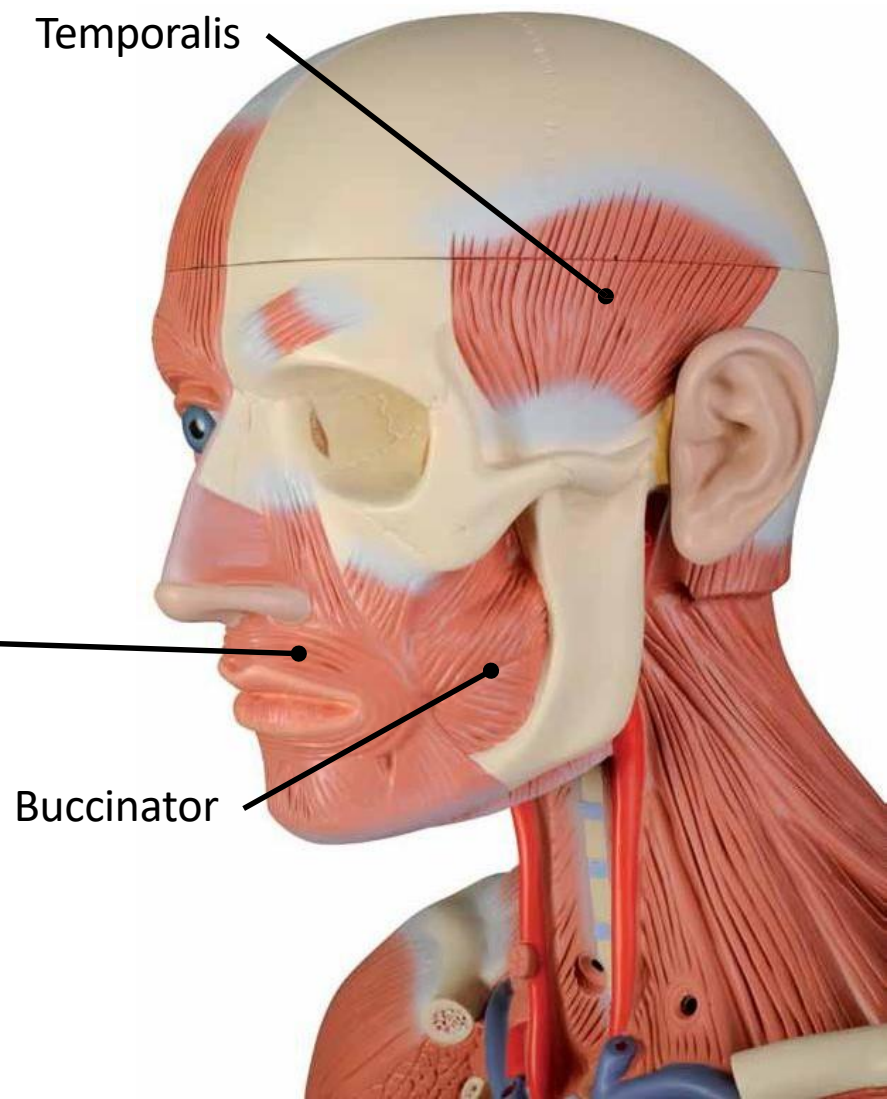

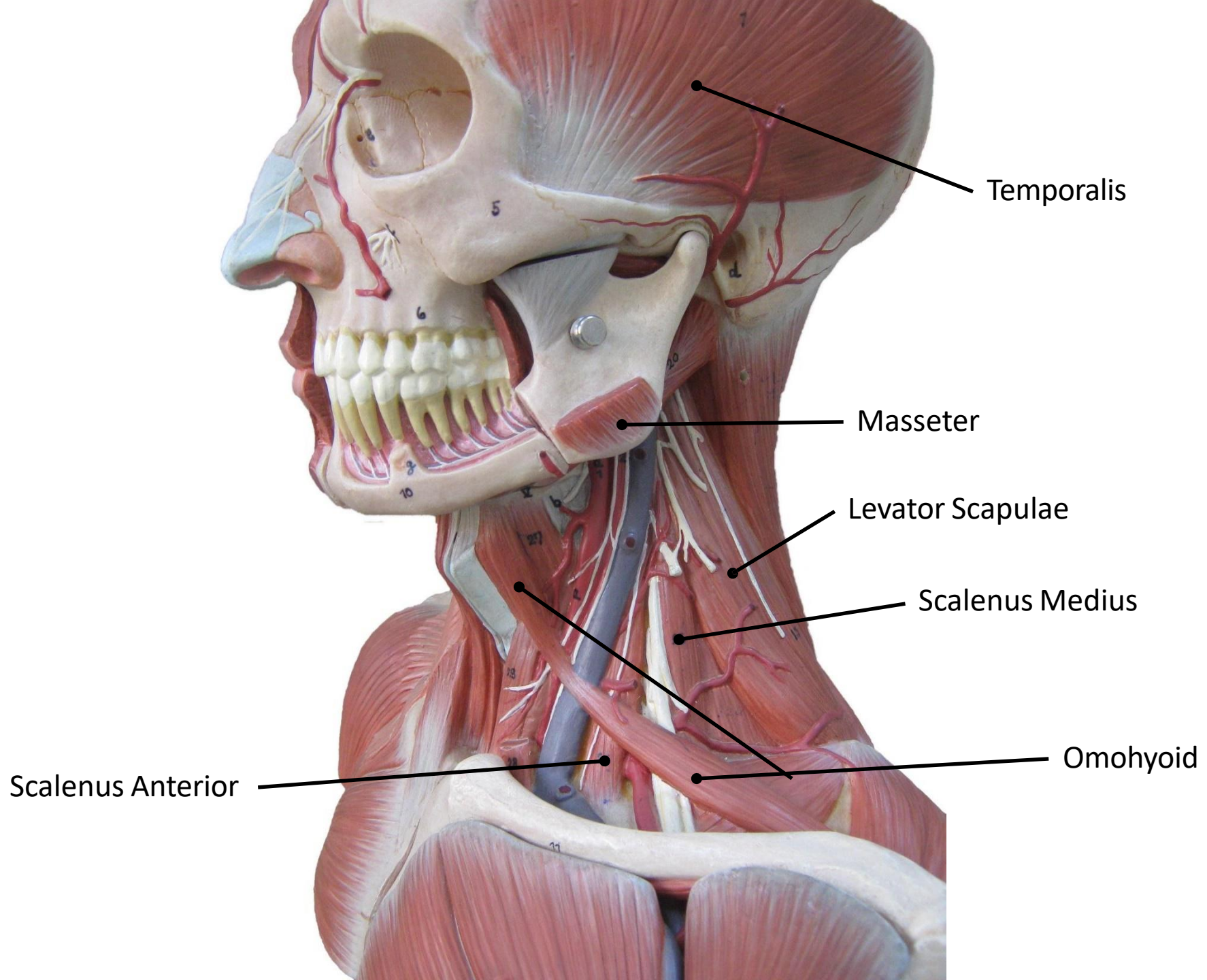

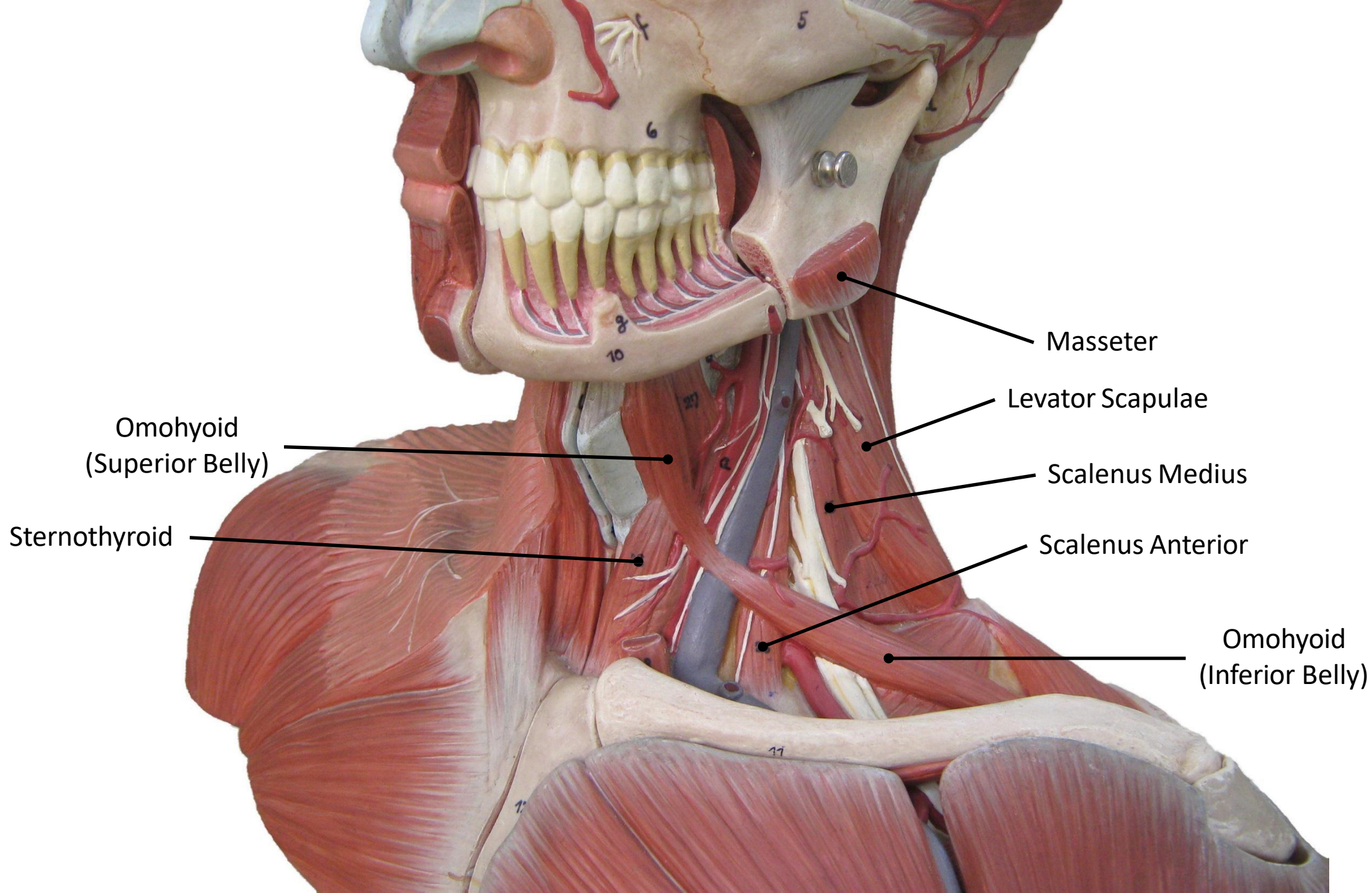

Masseter

Levator Scapulae

Scalenus Medius

Scalenus Anterior

Omohyoid  
(Superior Belly)

Sternothyroid

Omohyoid  
(Inferior Belly)

Quadratus Lumborum

Transversus  
Abdominis

Iliacus

Psoas Major

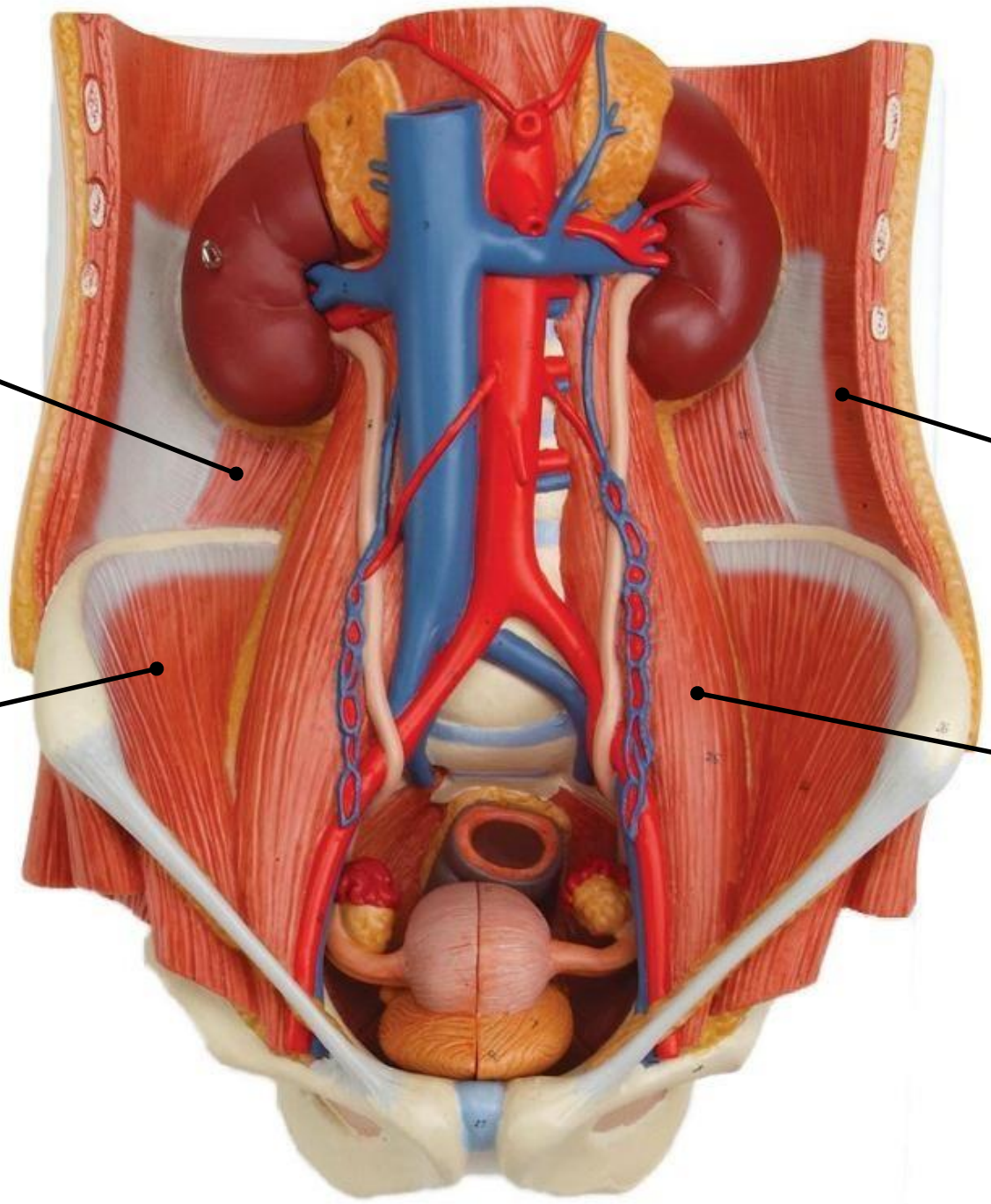

Quadratus Lumborum

Transversus  
Abdominis

Iliacus

Psoas Major

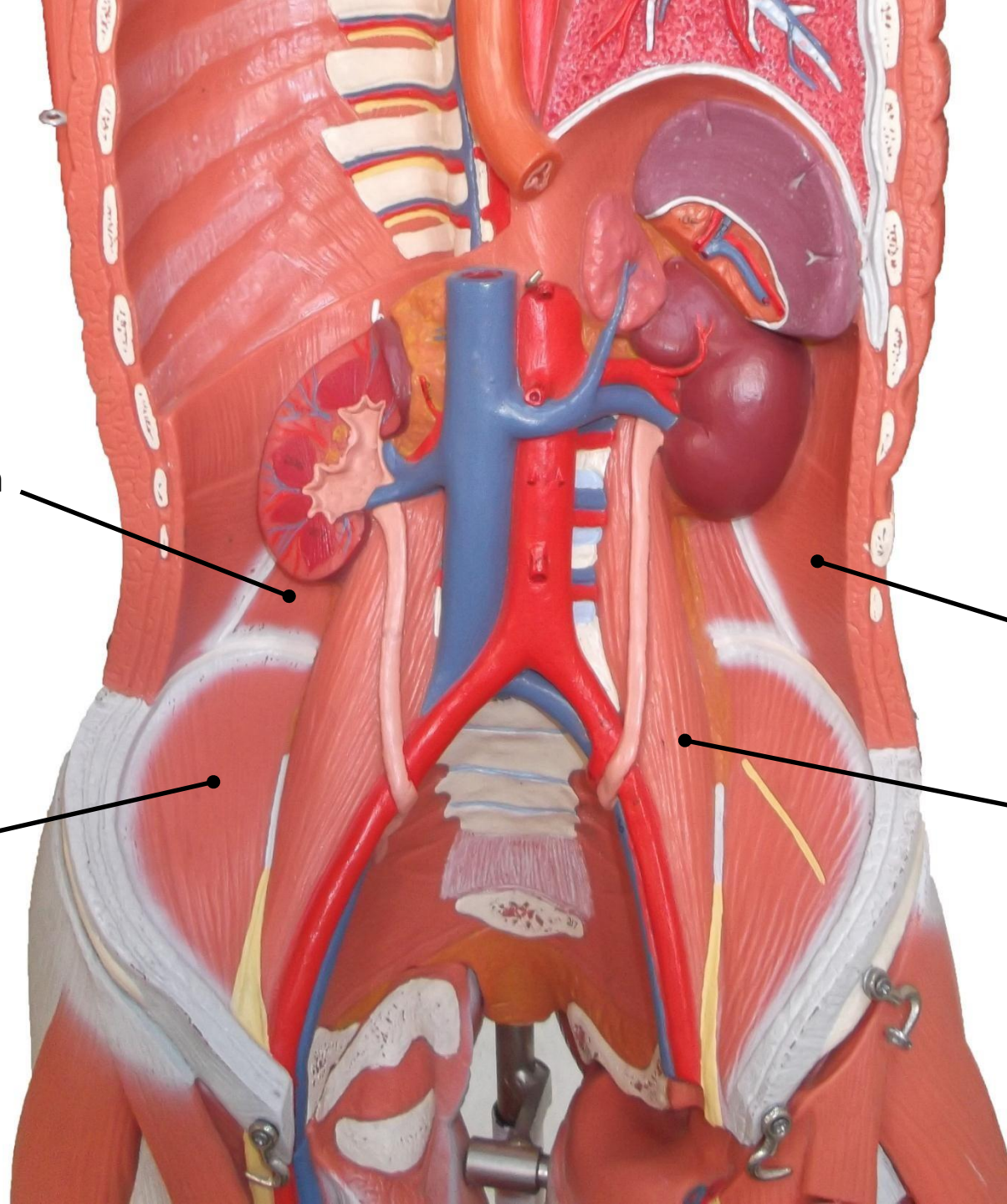

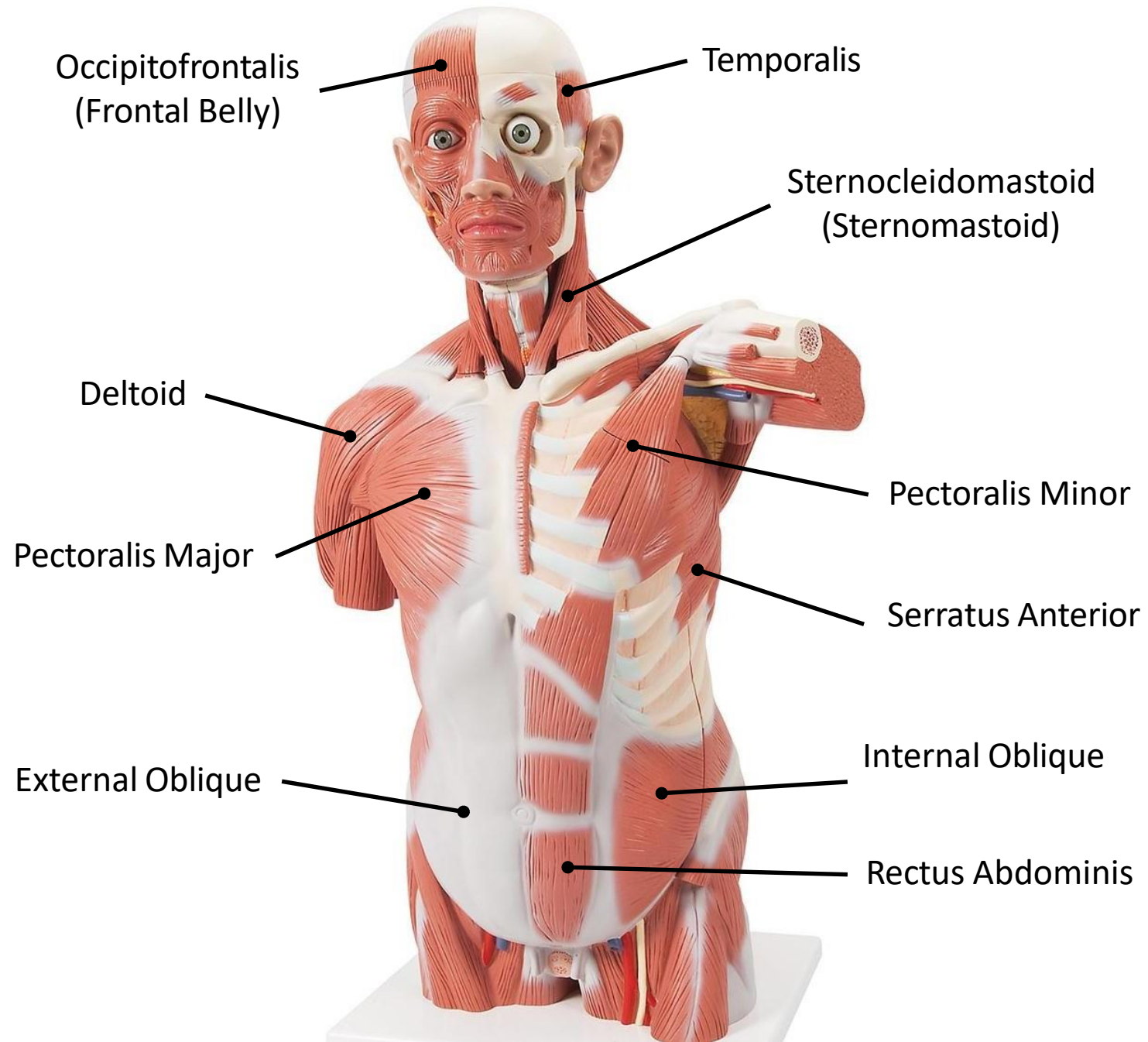

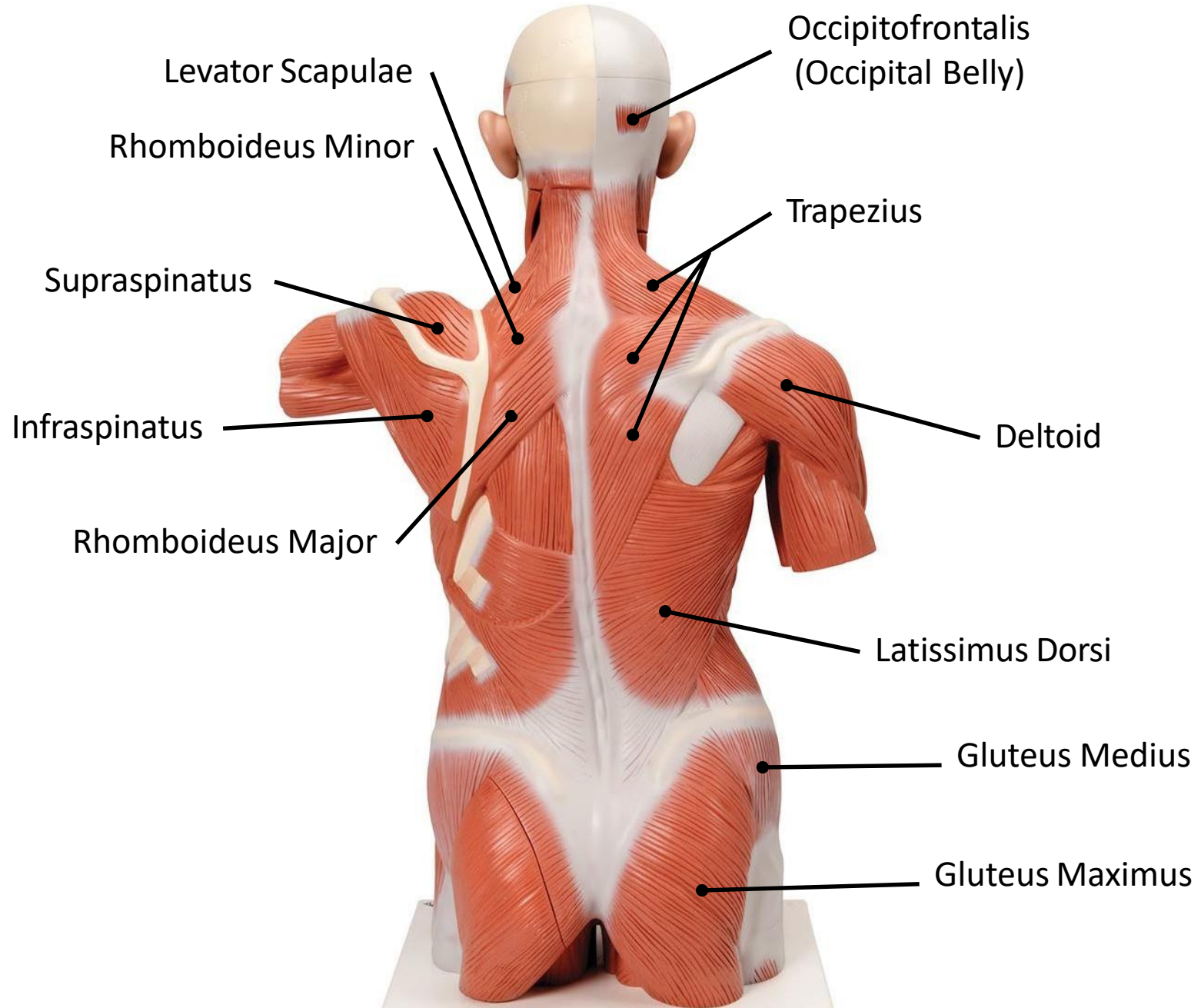

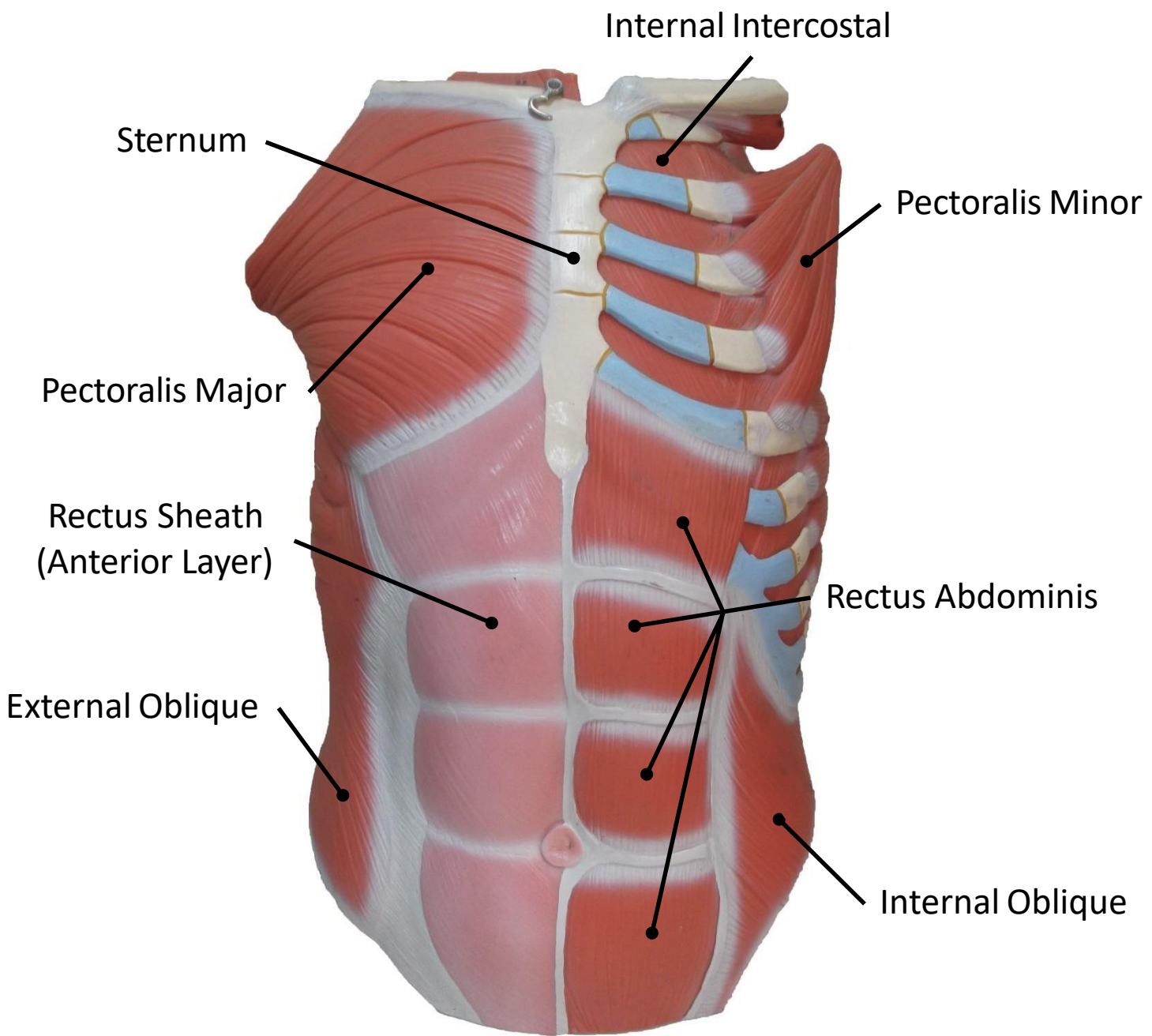

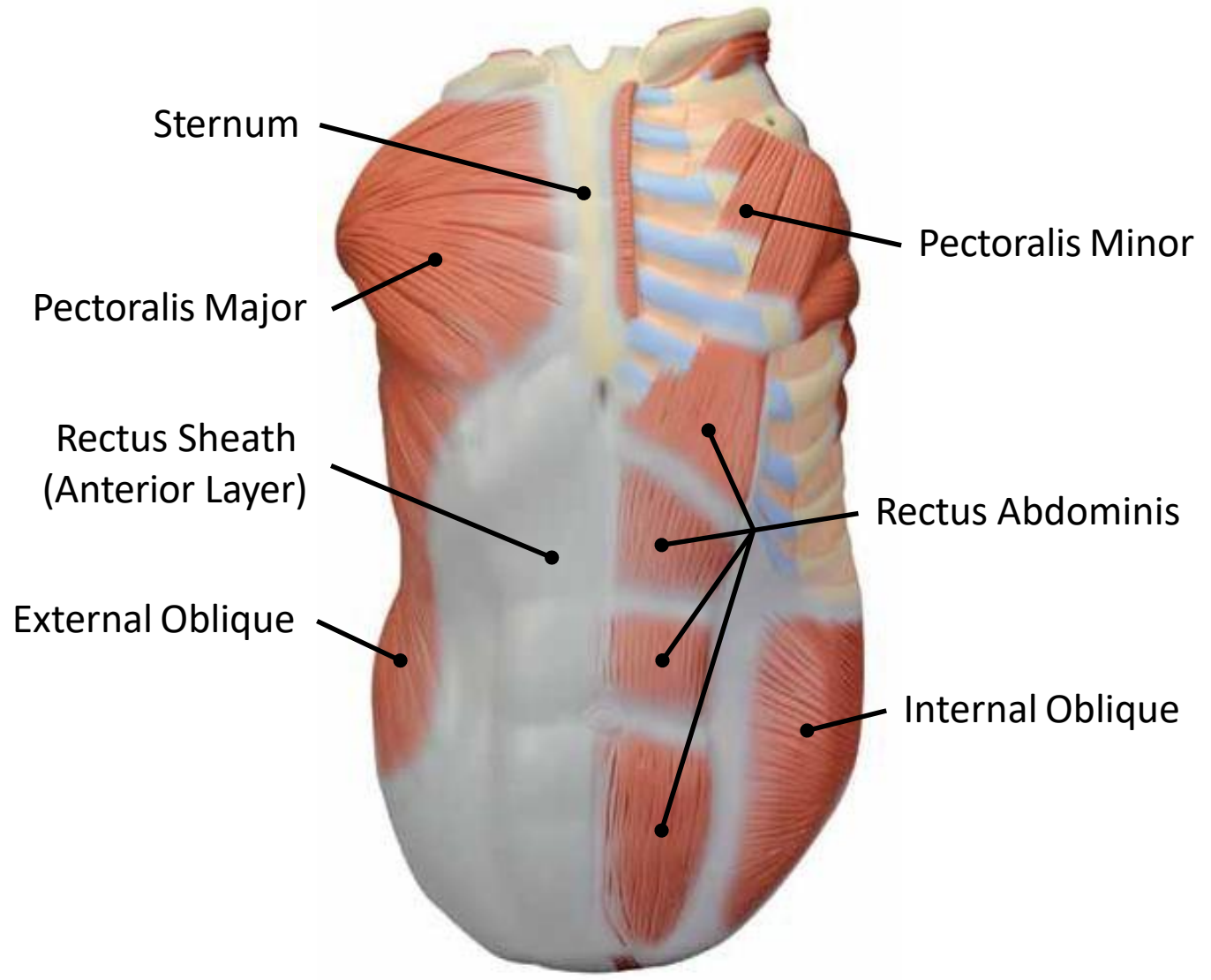

Sternum

Pectoralis Minor

Pectoralis Major

Rectus Sheath  
(Anterior Layer)

Rectus Abdominis

External Oblique

Internal Oblique