# **Lab 5**

## **Muscles of Upper Limb**

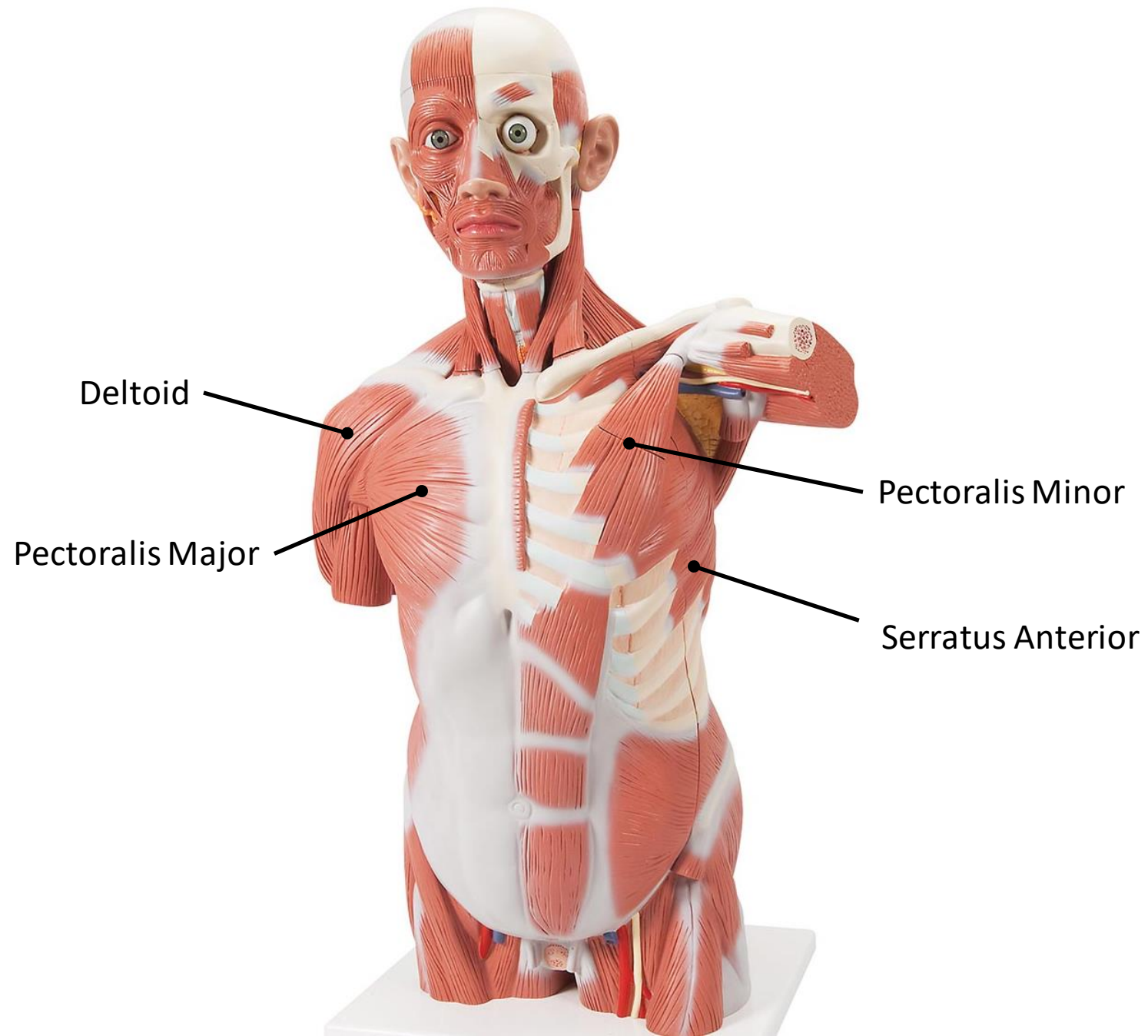

Deltoid

Pectoralis Major

Pectoralis Minor

Serratus Anterior



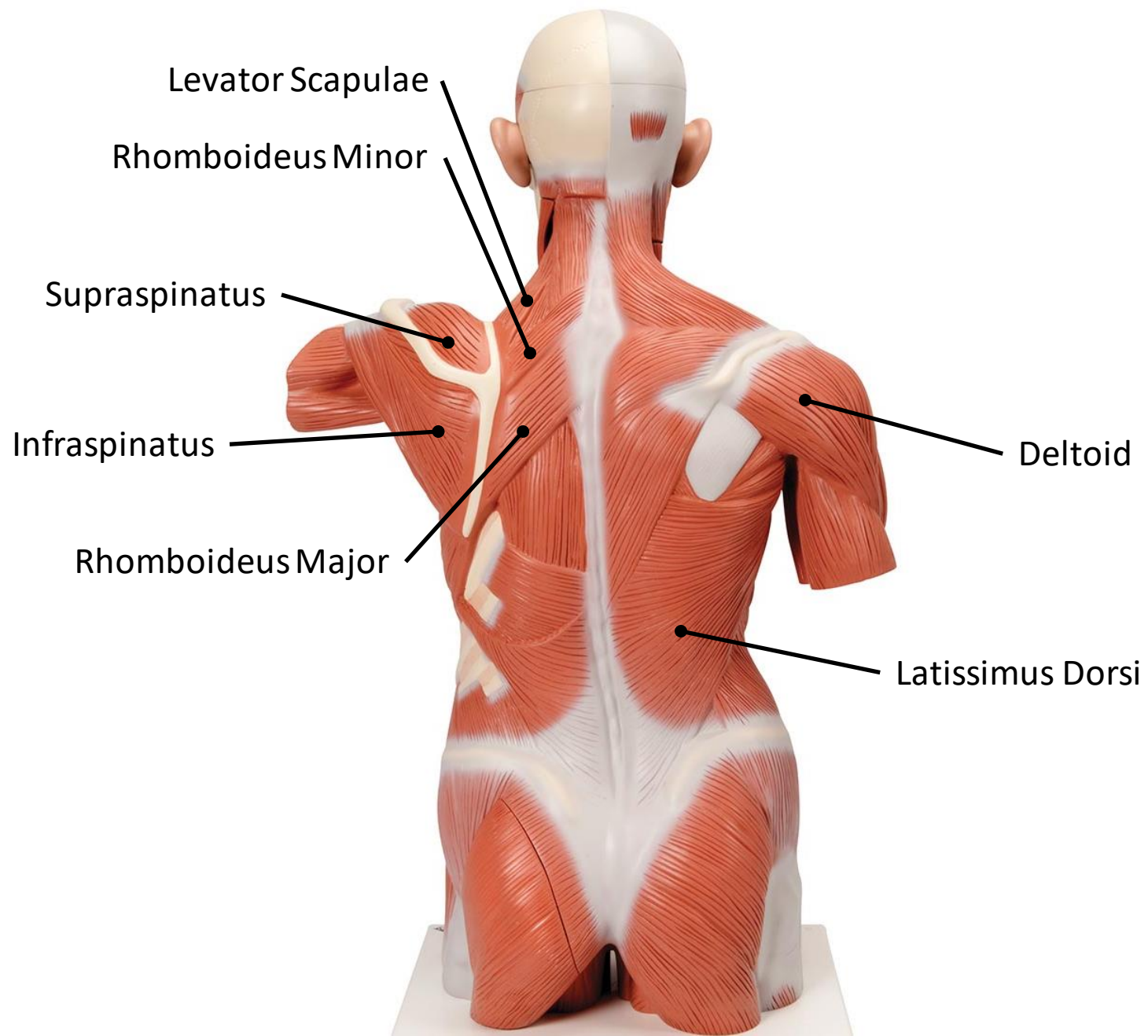

Levator Scapulae

Rhomboideus Minor

Supraspinatus

Infraspinatus

Rhomboideus Major

Deltoid

Latissimus Dorsi





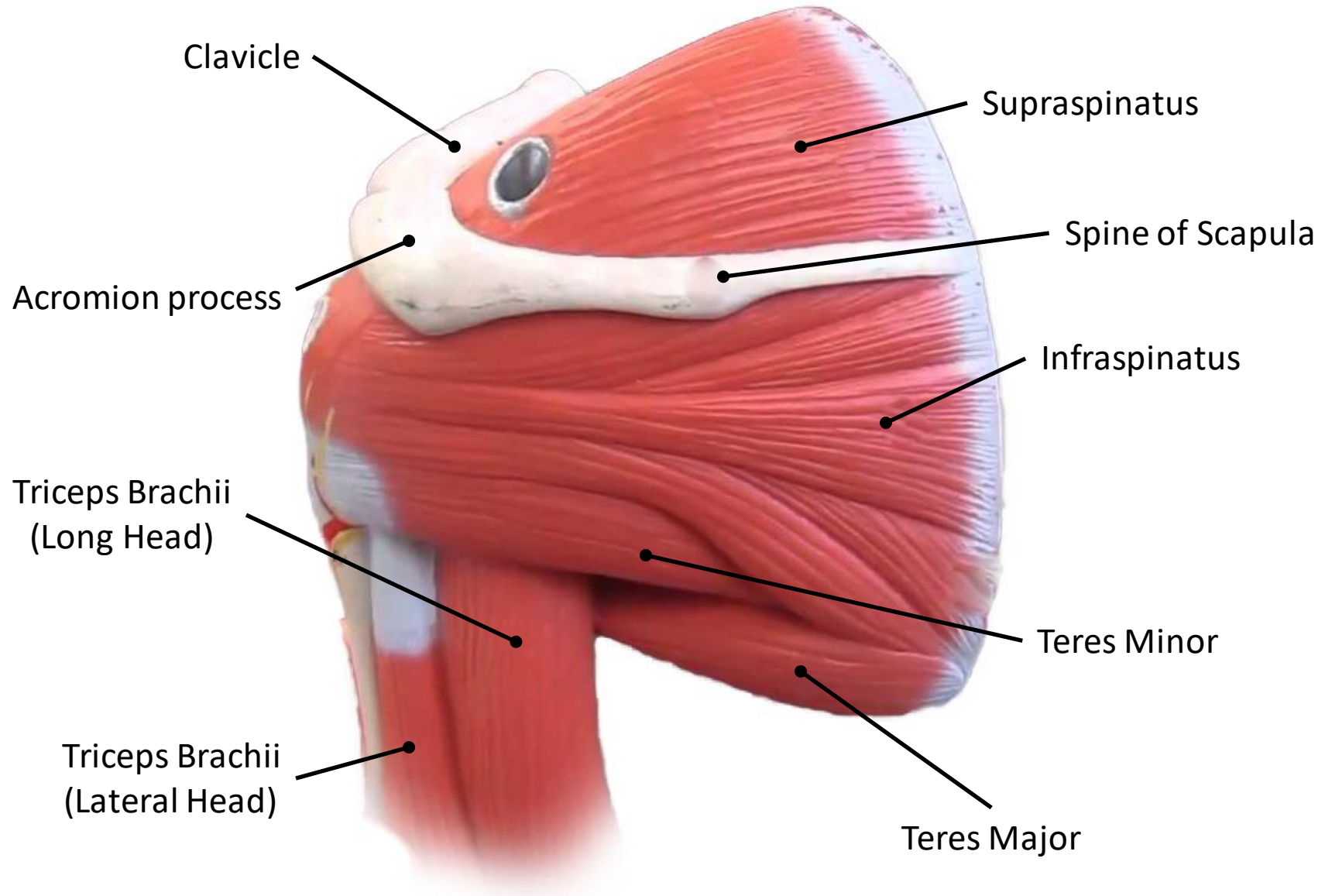

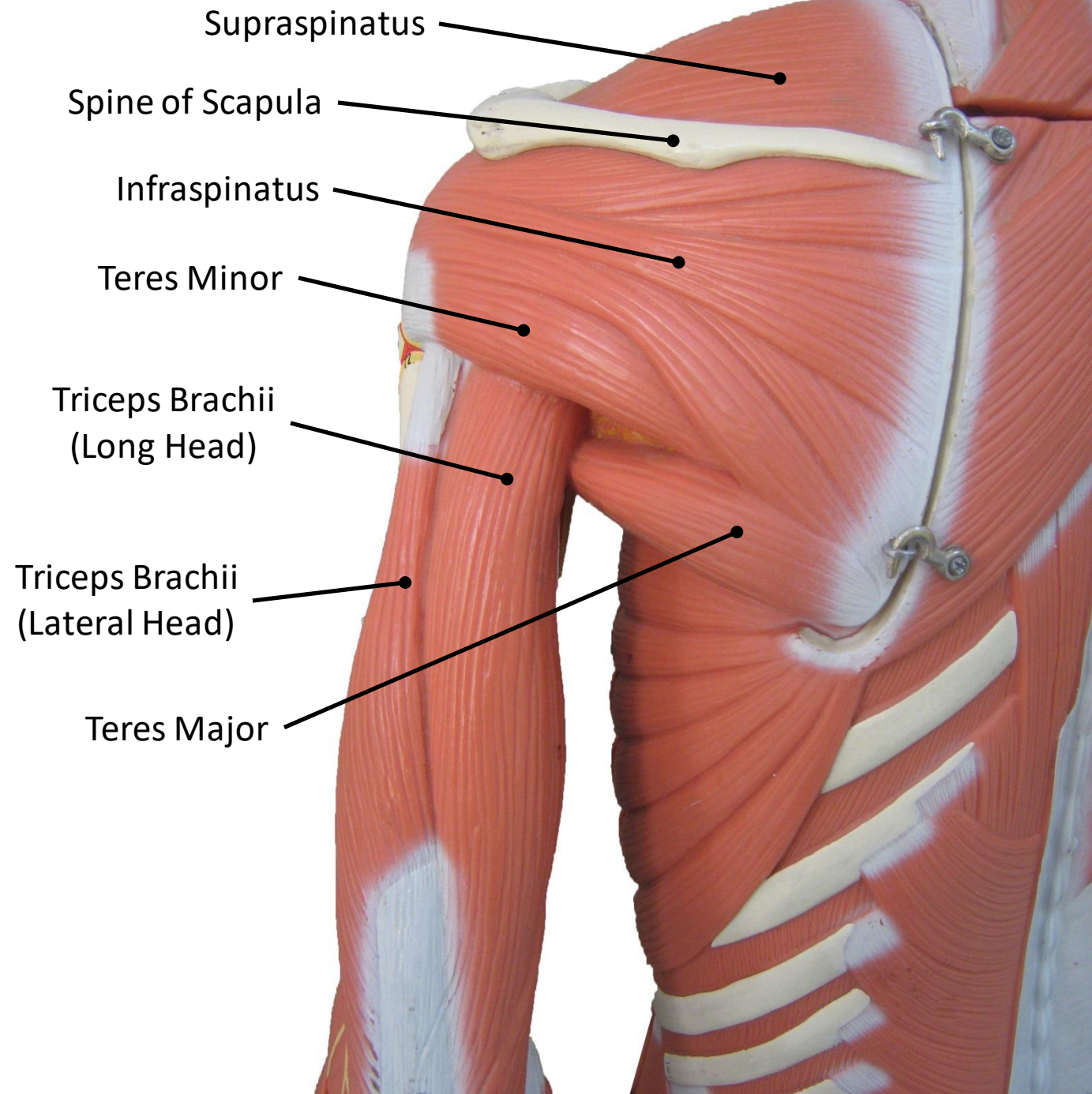

Biceps Brachii  
(Short Head)

Biceps Brachii  
(Long Head)

Subscapularis

Coracobrachialis

Biceps Brachii

Brachialis

Pronator Teres

Brachioradialis





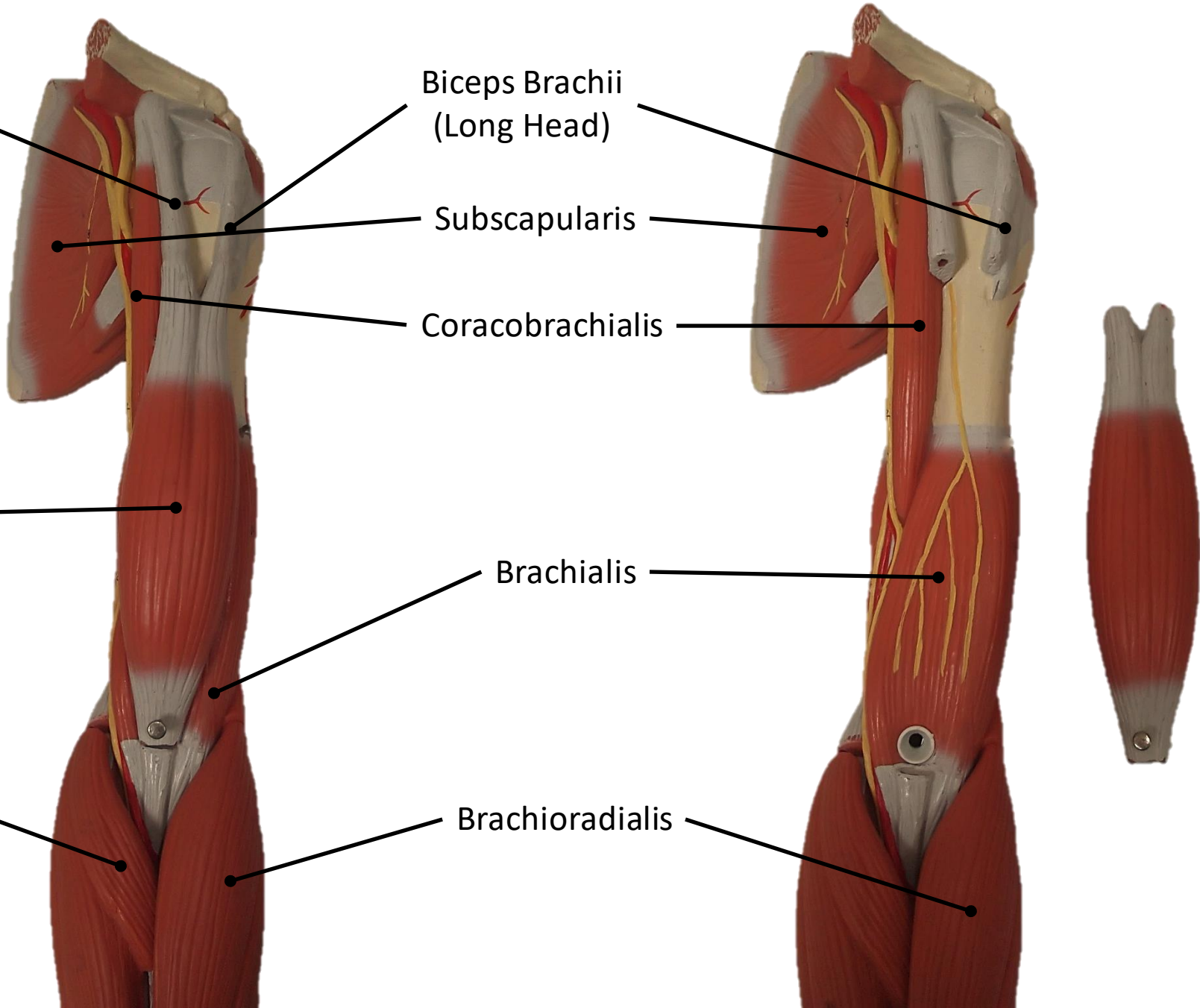

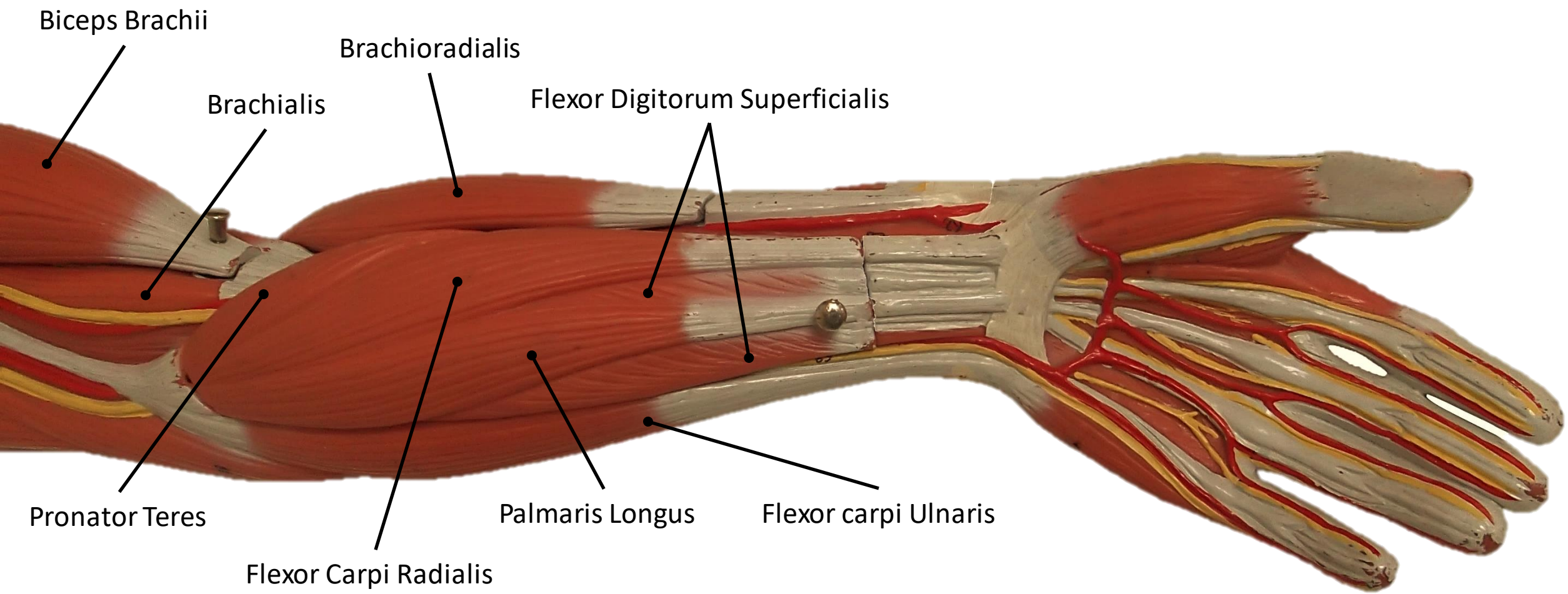

Biceps Brachii



Brachioradialis



Brachialis



Flexor Digitorum Superficialis



Pronator Teres



Flexor Carpi Radialis

Palmaris Longus



Flexor carpi Ulnaris





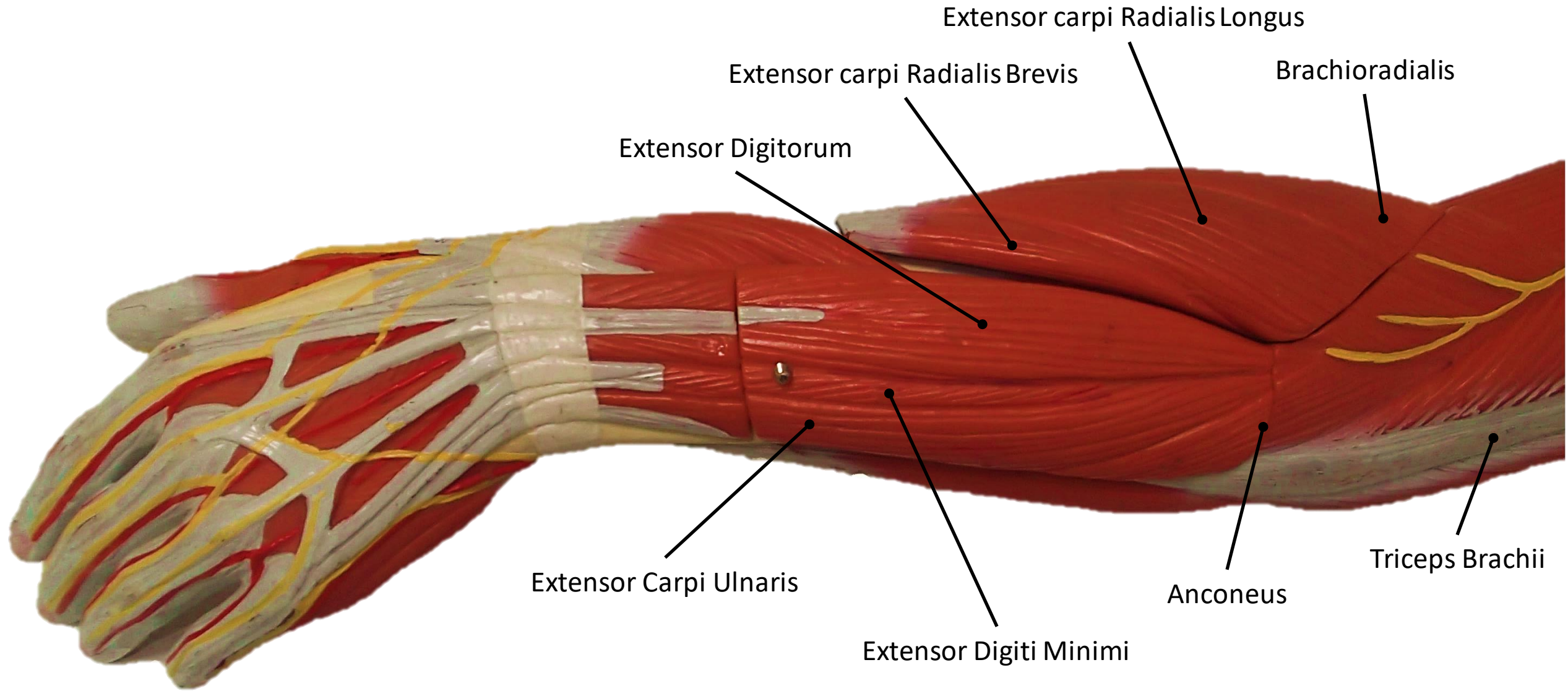

Extensor carpi Radialis Longus

Extensor carpi Radialis Brevis

Brachioradialis

Extensor Digitorum

Extensor Carpi Ulnaris

Extensor Digiti Minimi

Anconeus

Triceps Brachii



